Axial Abdomen CT Anatomy

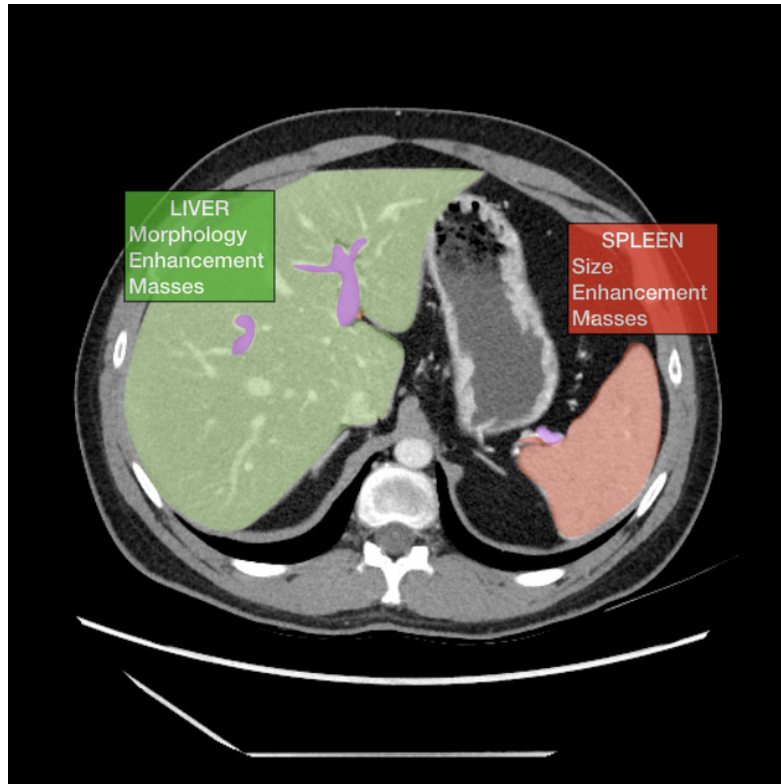

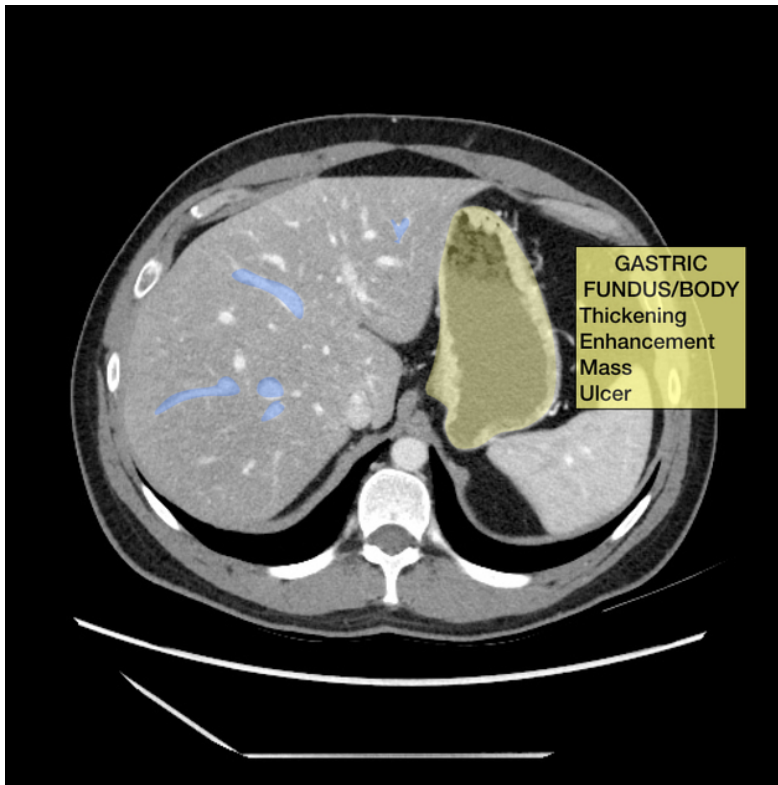

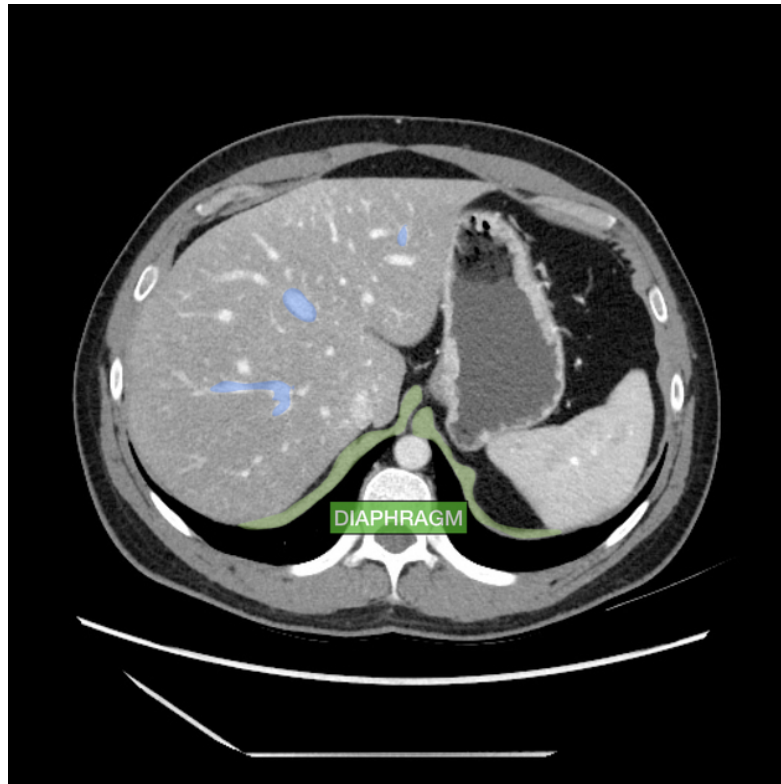

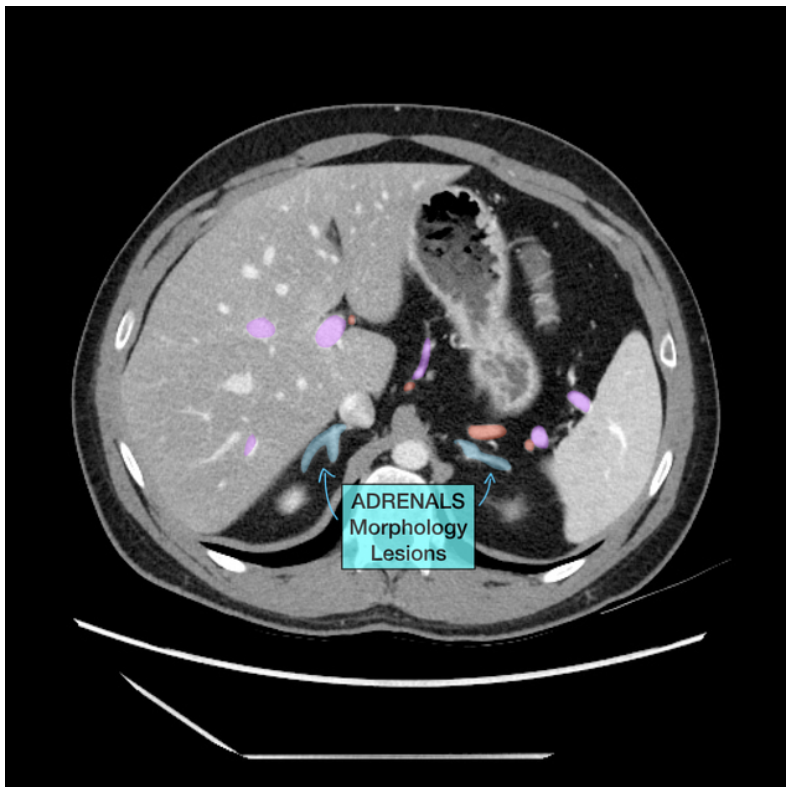

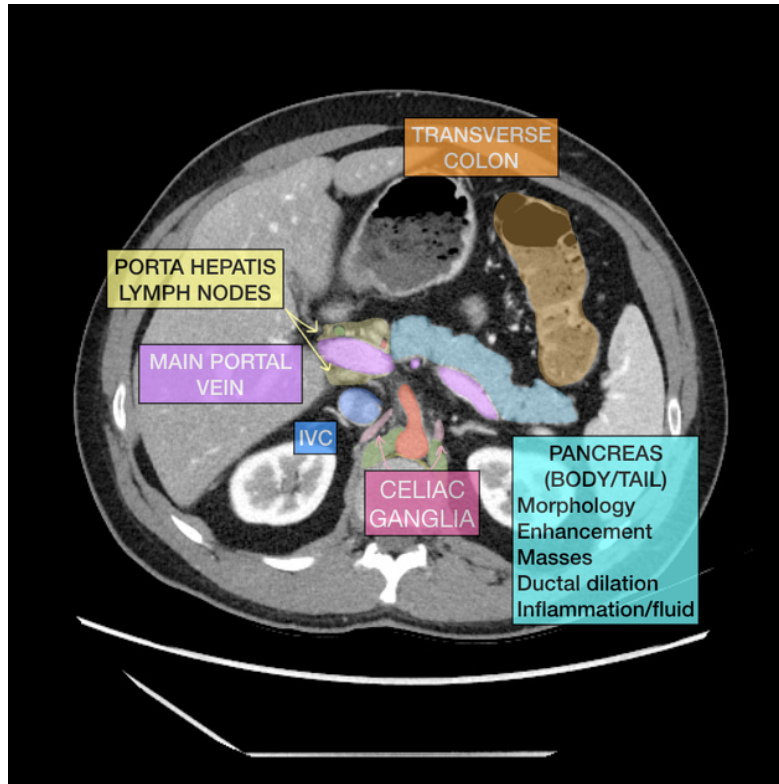

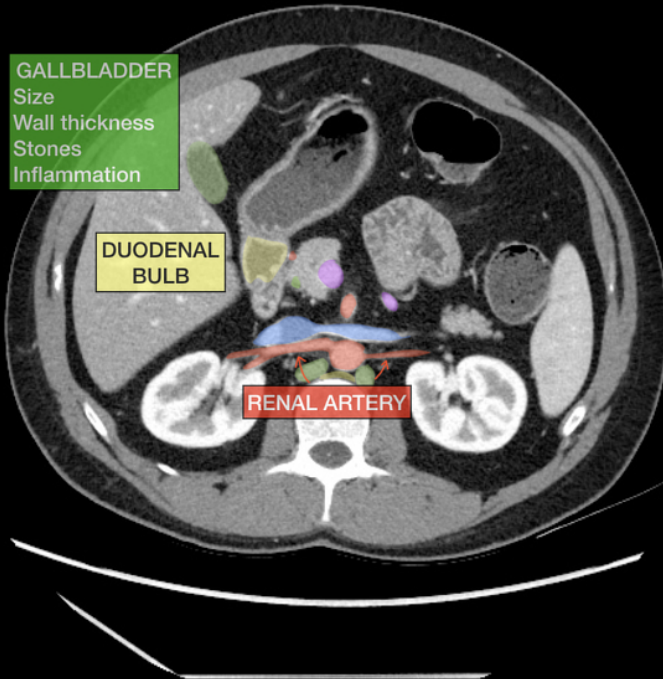

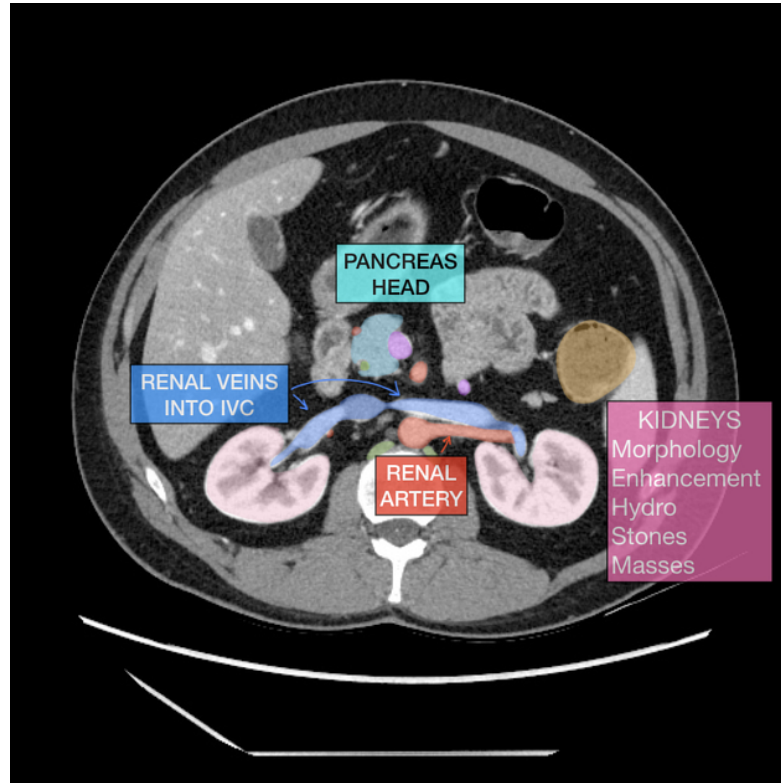

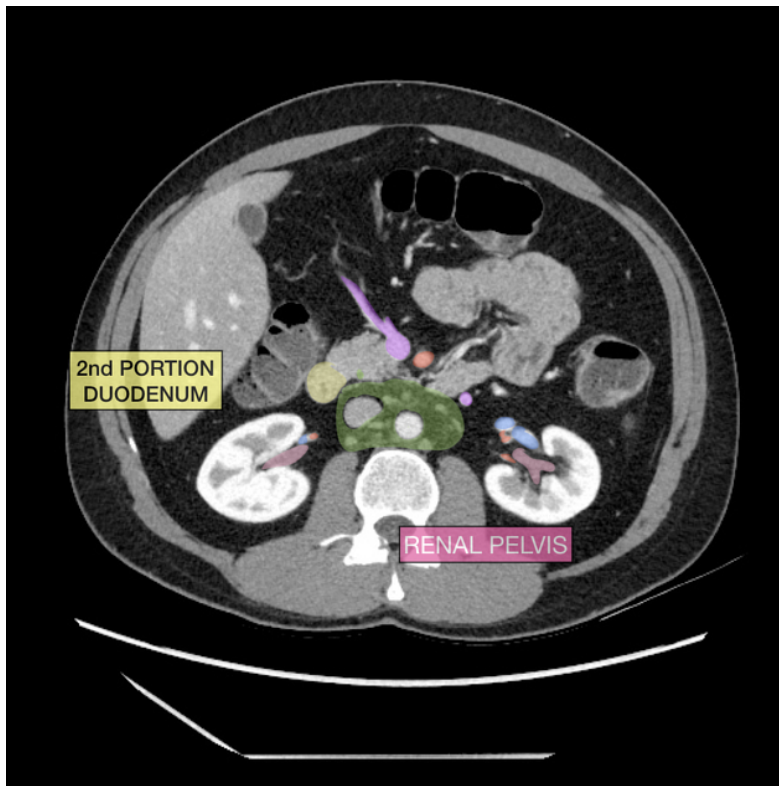

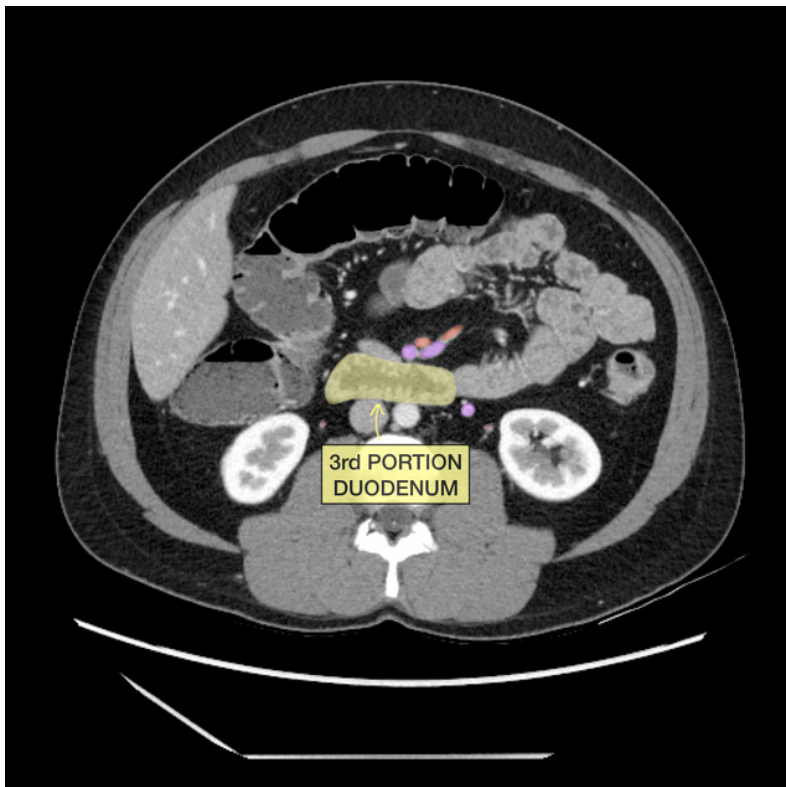

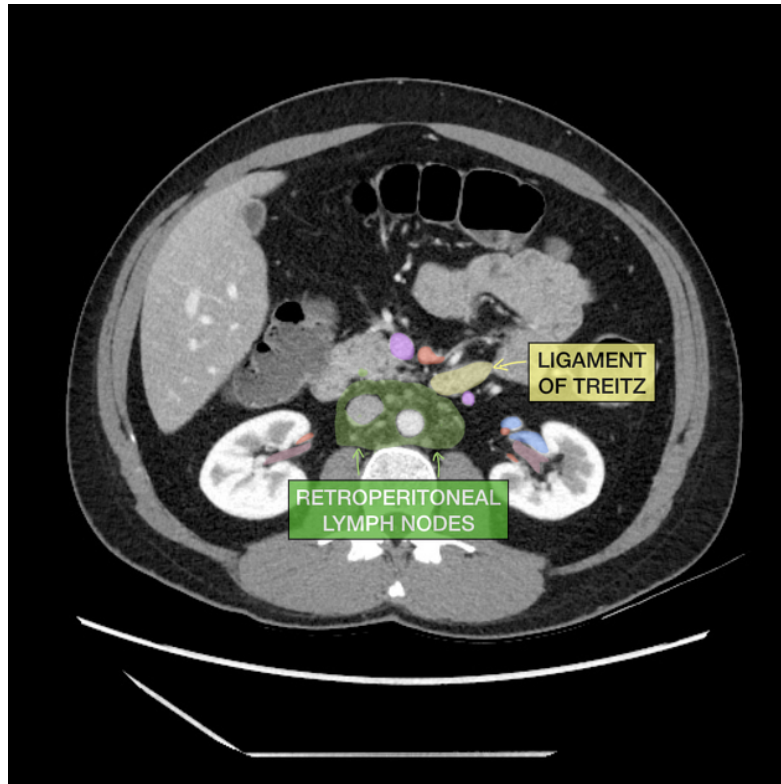

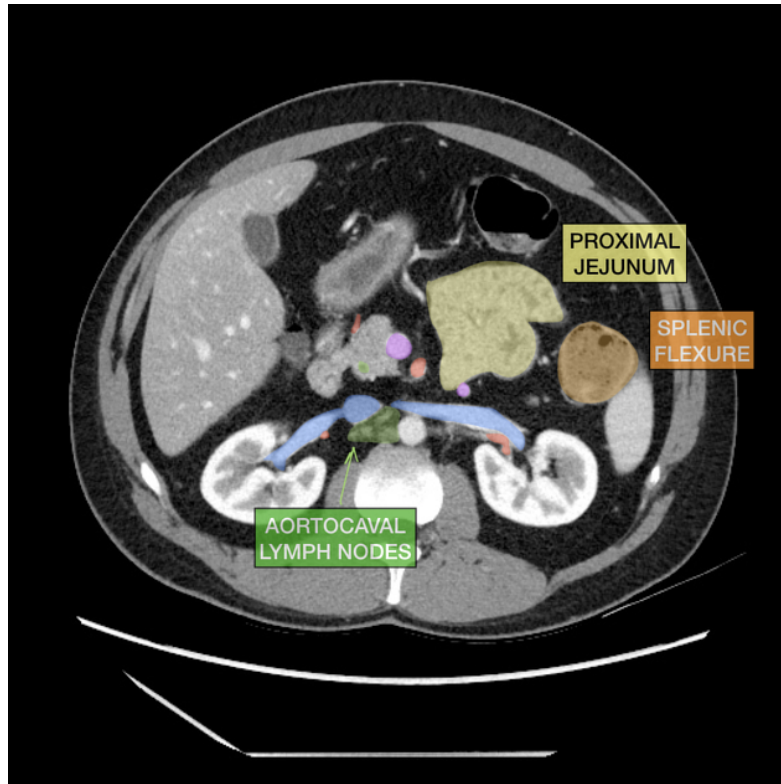

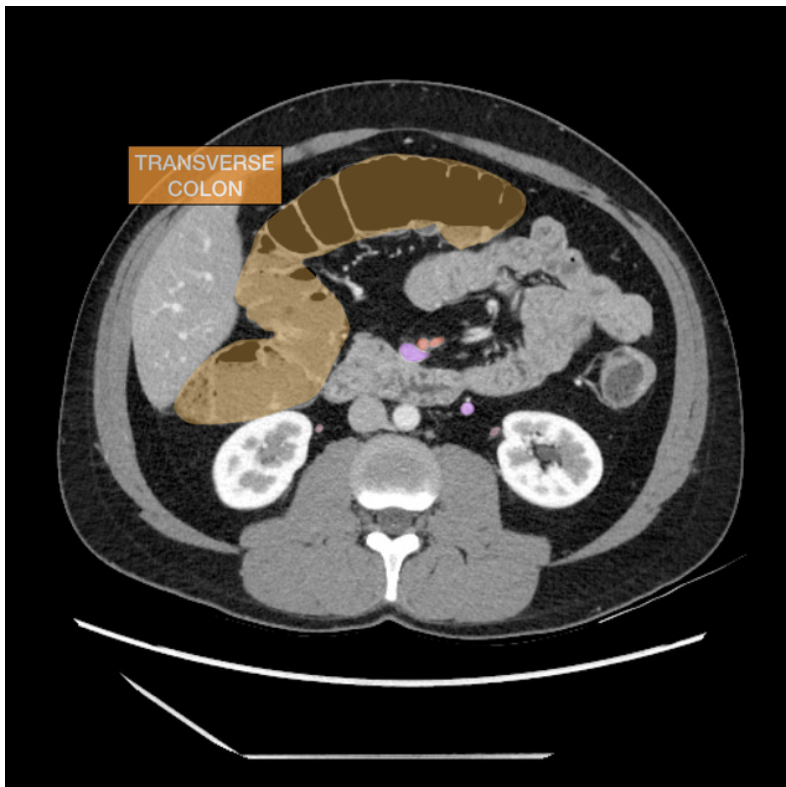

TRANSVERSE
COLON

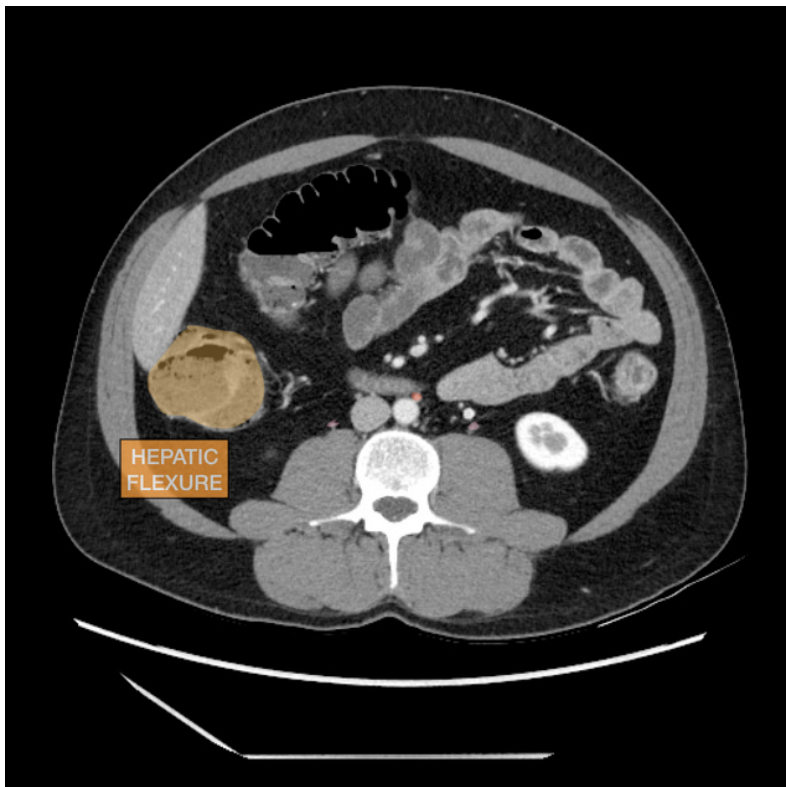

HEPATIC
FLEXURE

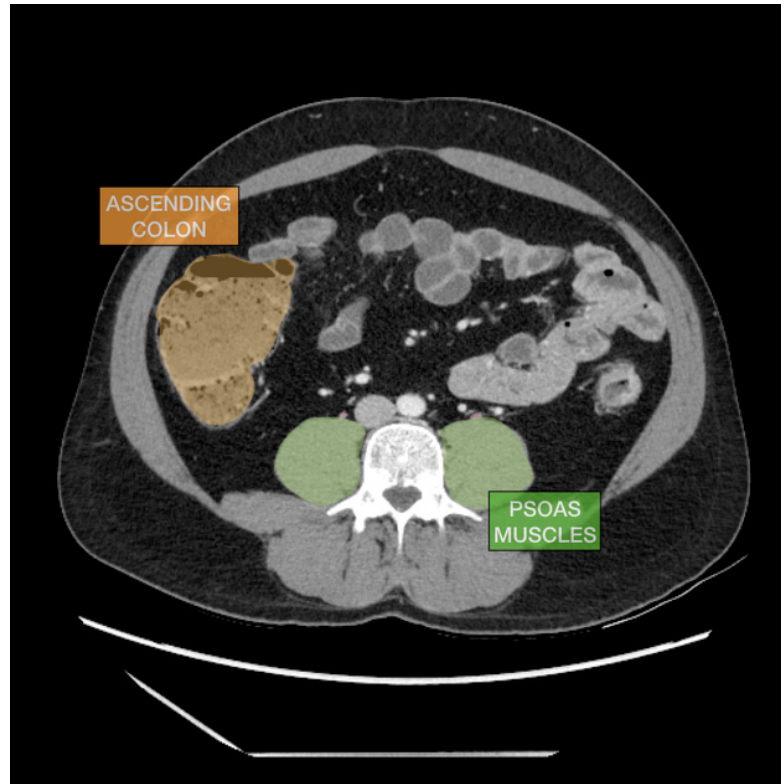

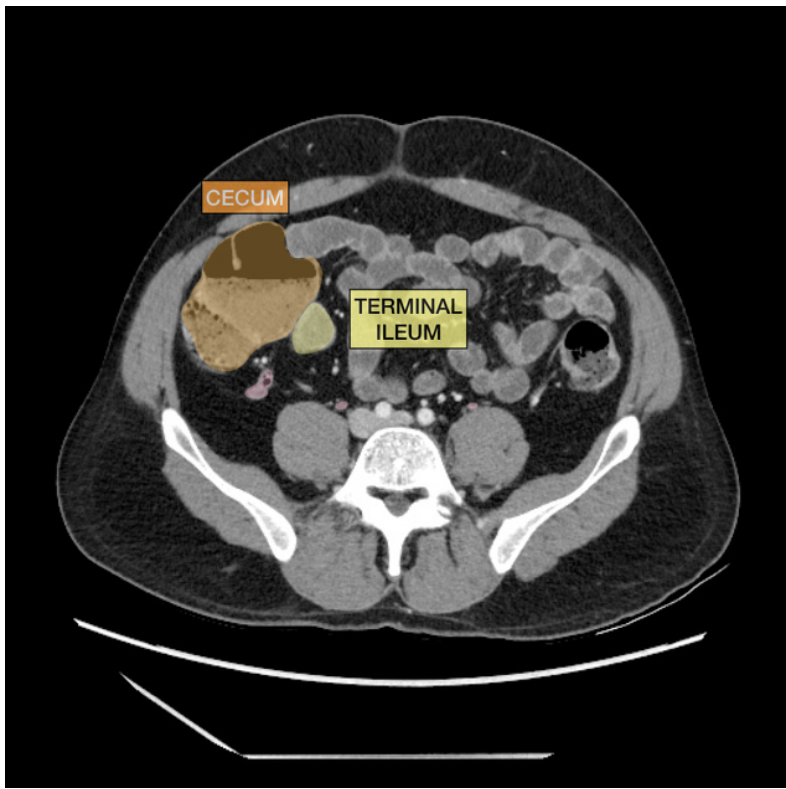

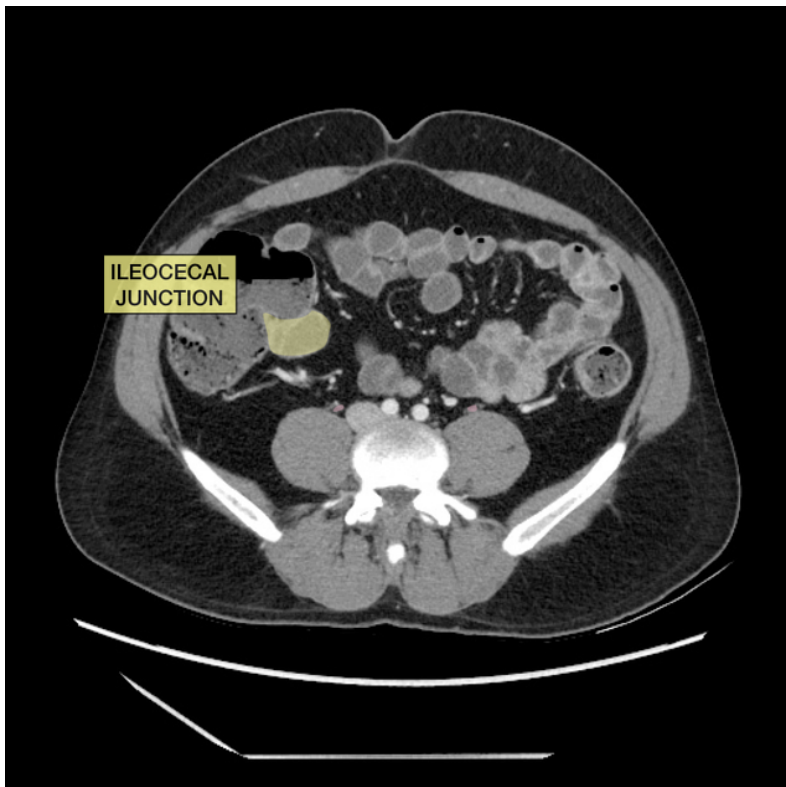

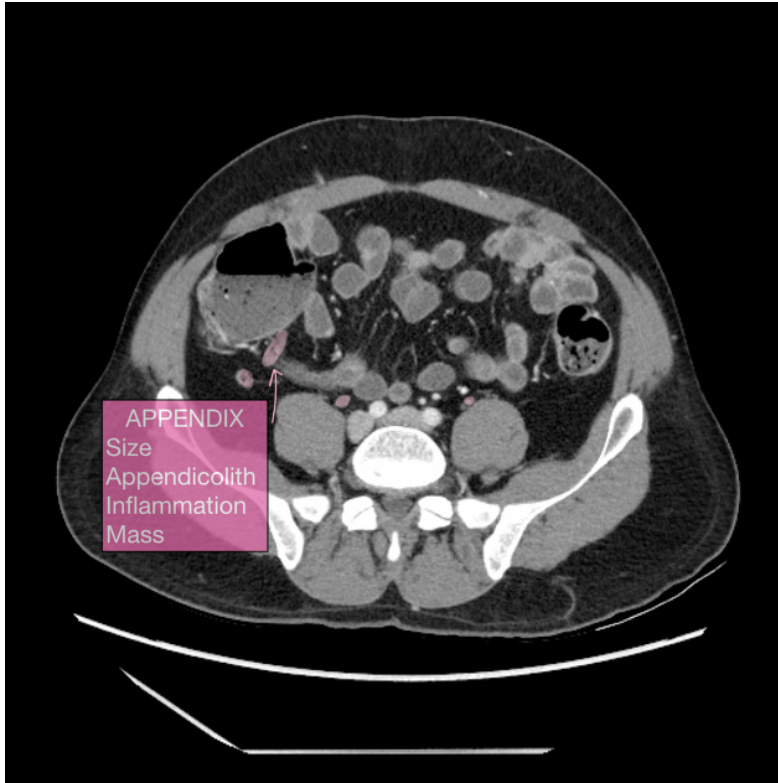

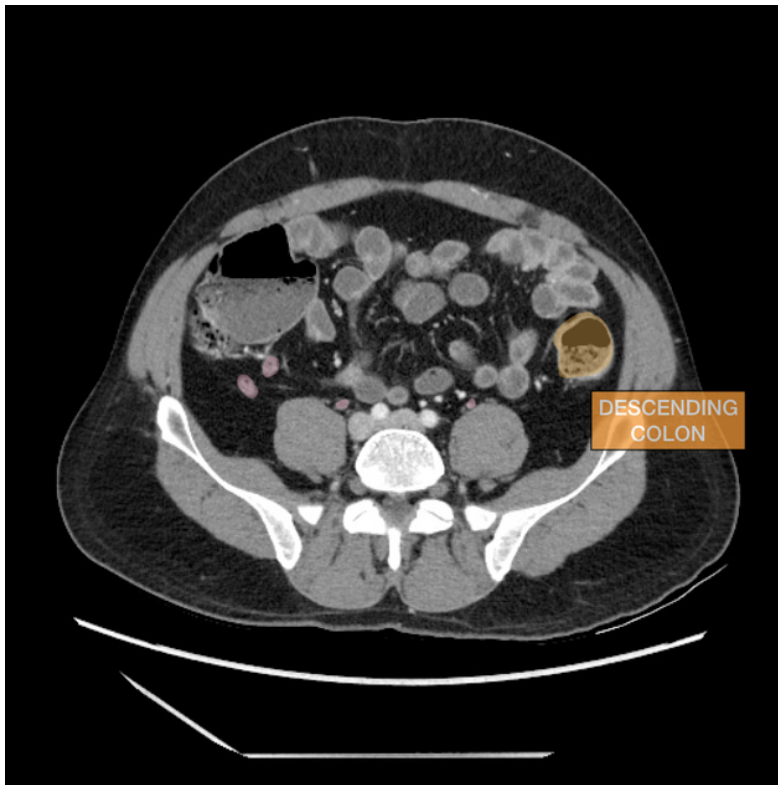

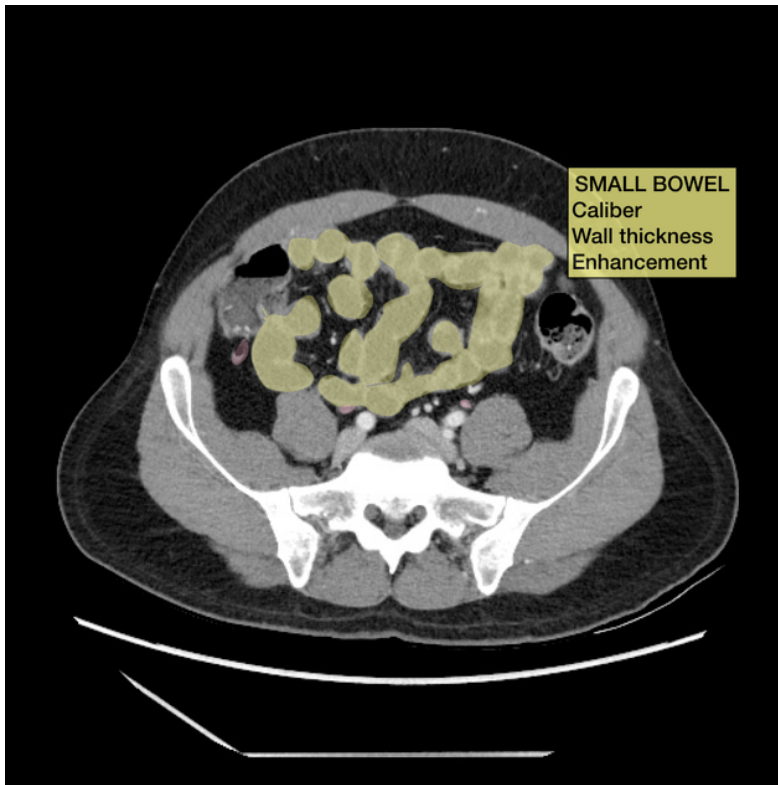

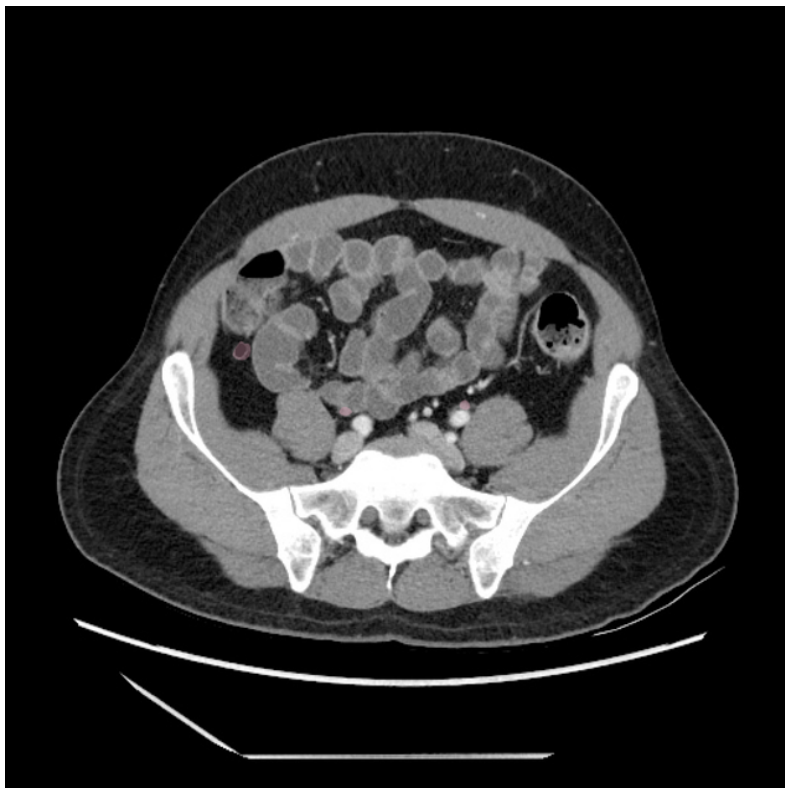

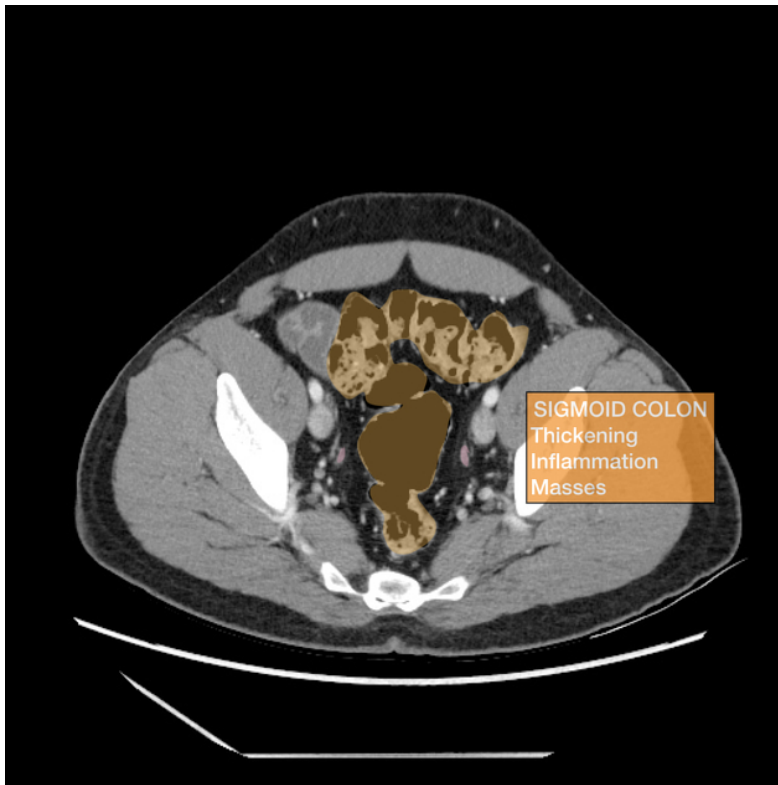

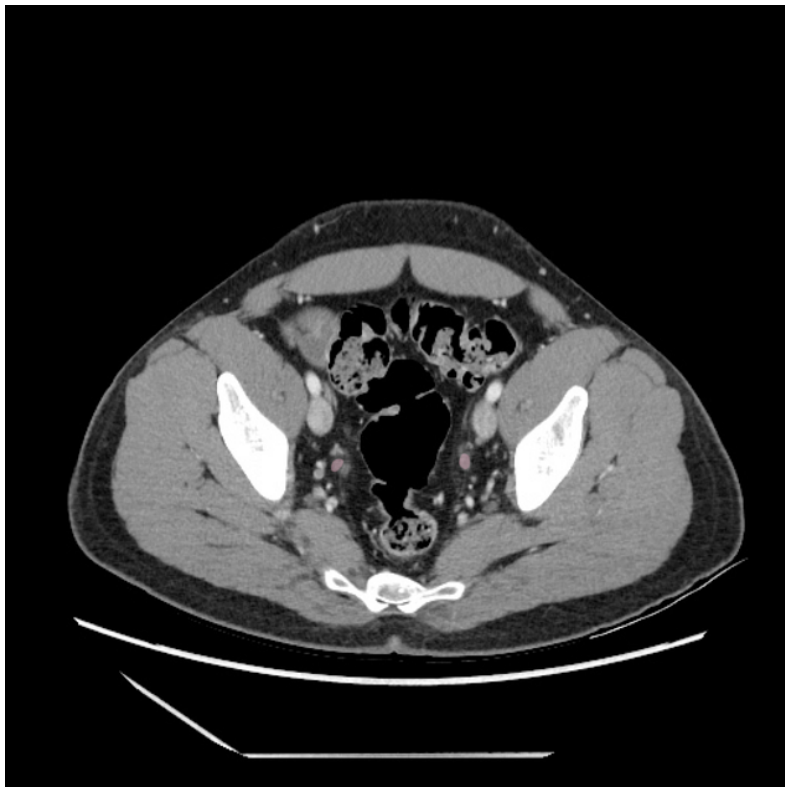

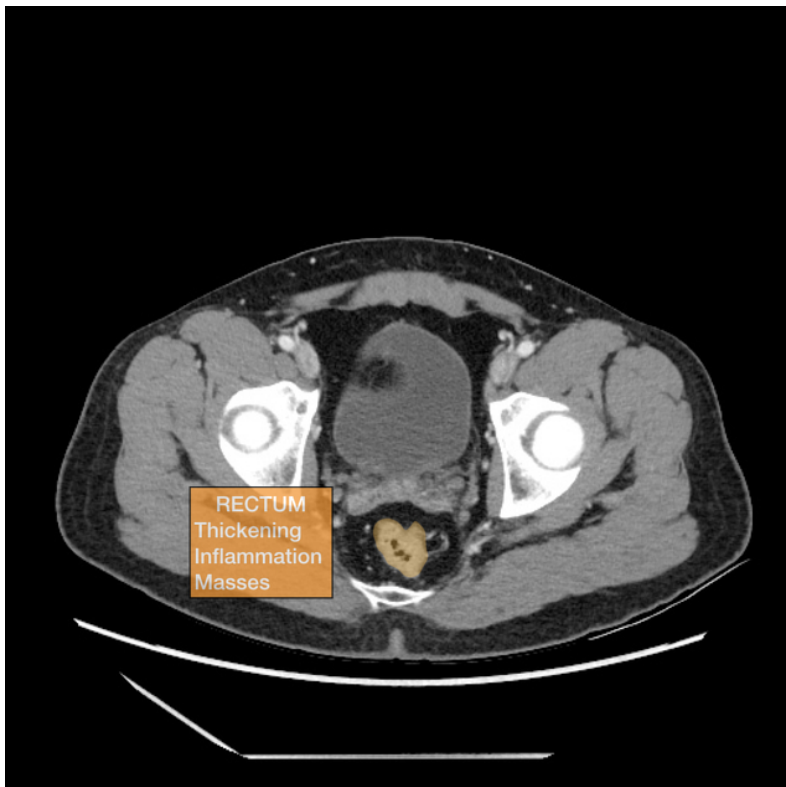

RECTUM
Thickening
Inflammation
Masses

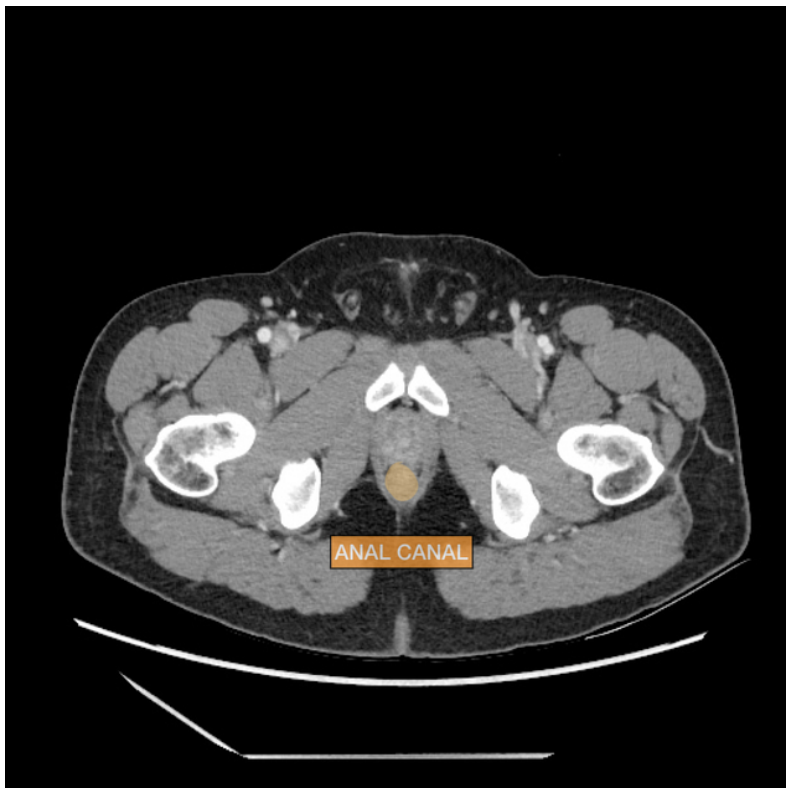

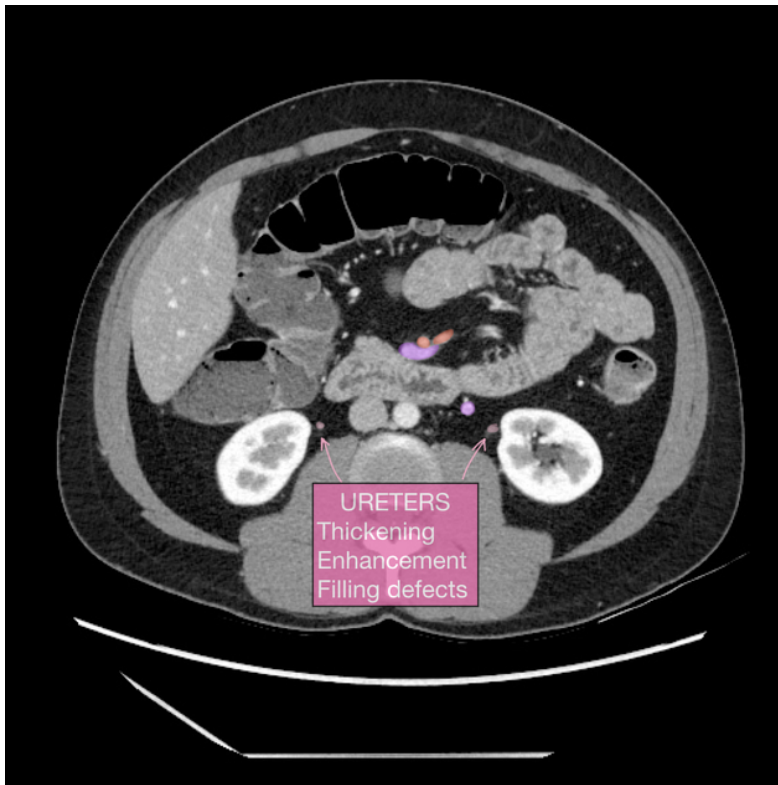

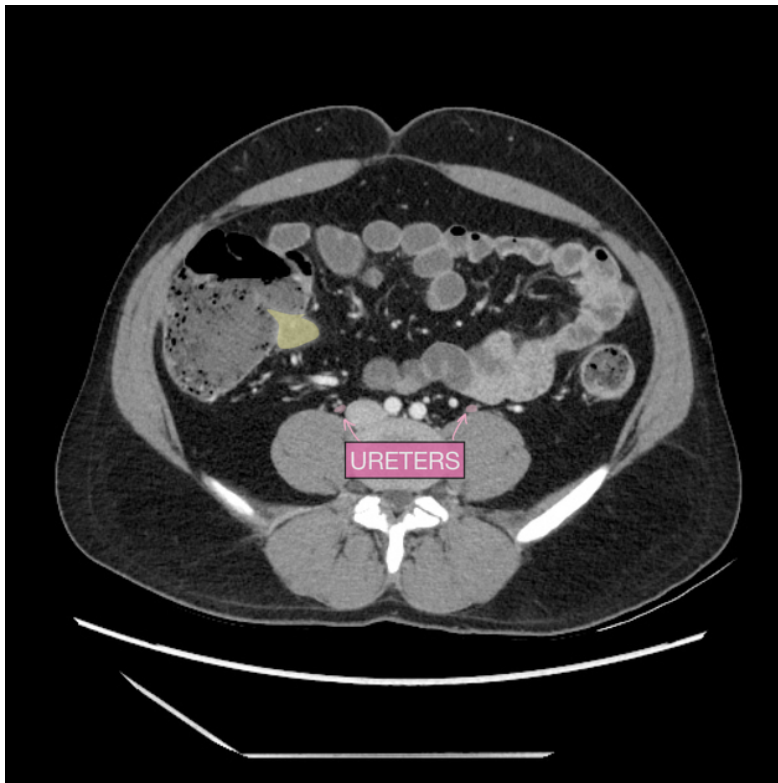

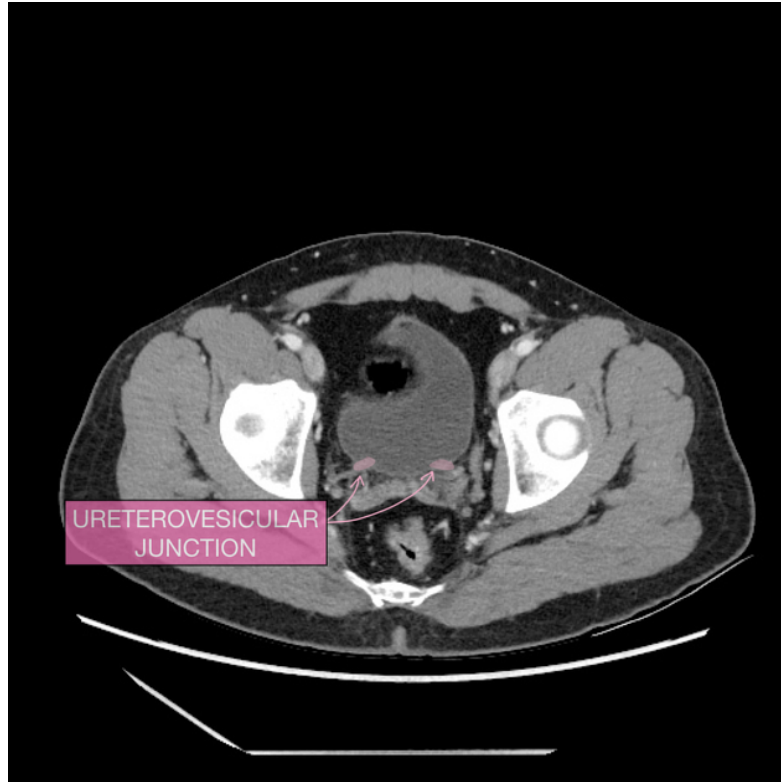

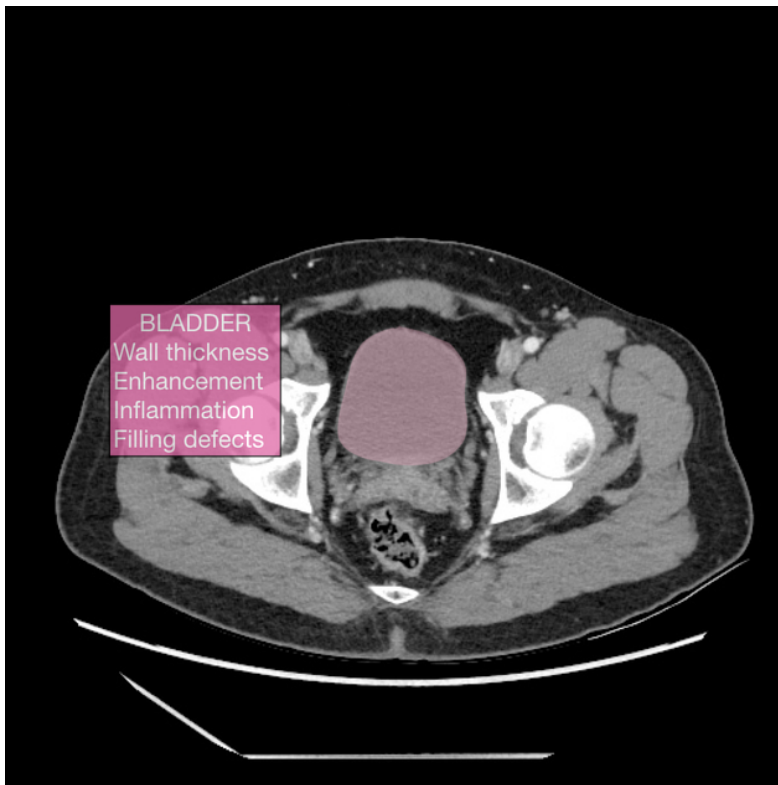

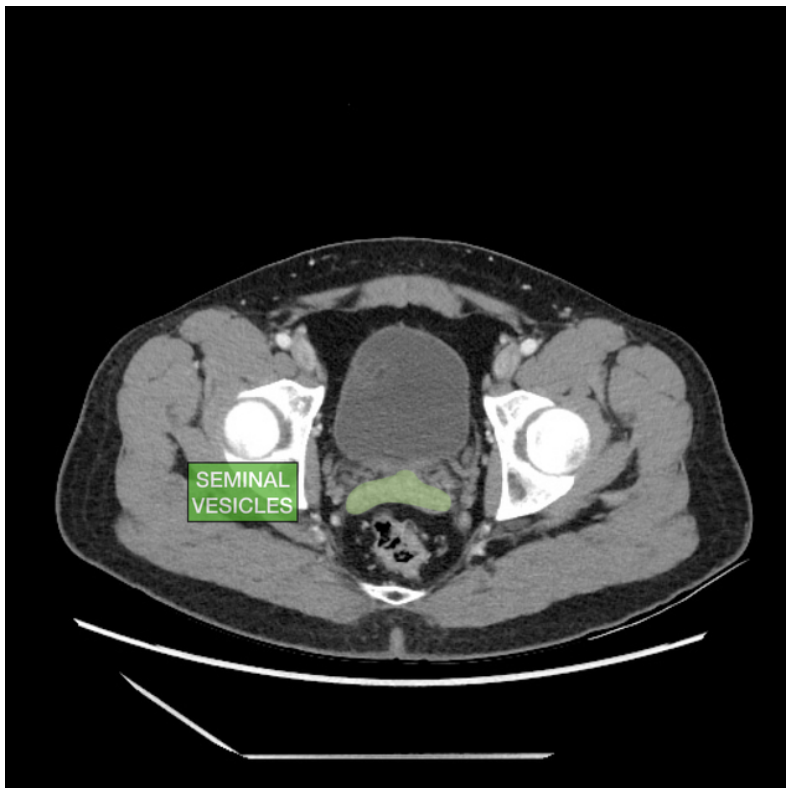

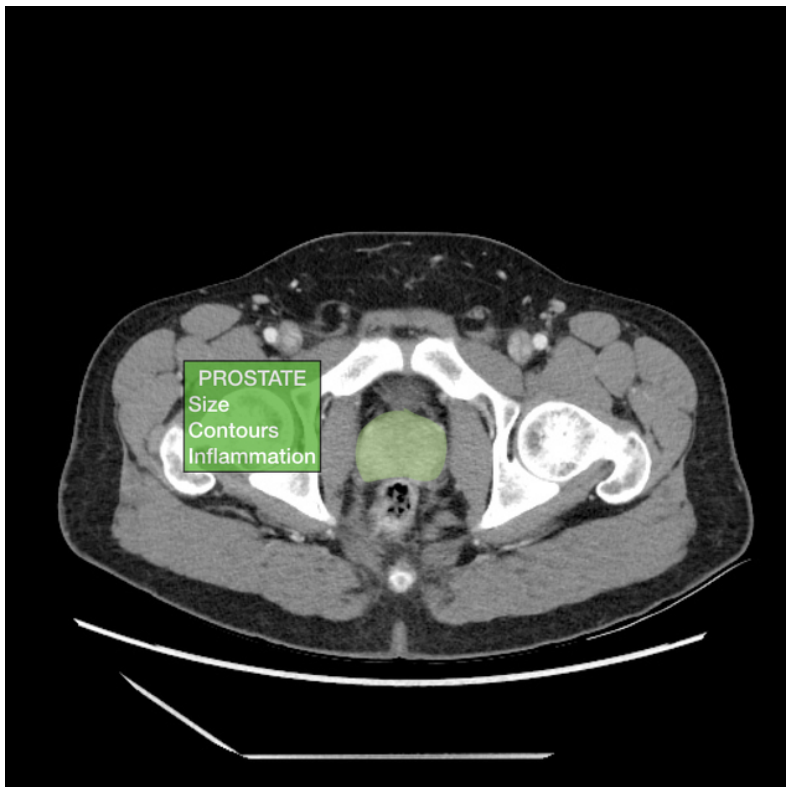

PROSTATE
Size
Contours
Inflammation

