

genito-urinary cases

Dr. Shatha Tarawneh
MD, JBR.

Case 1





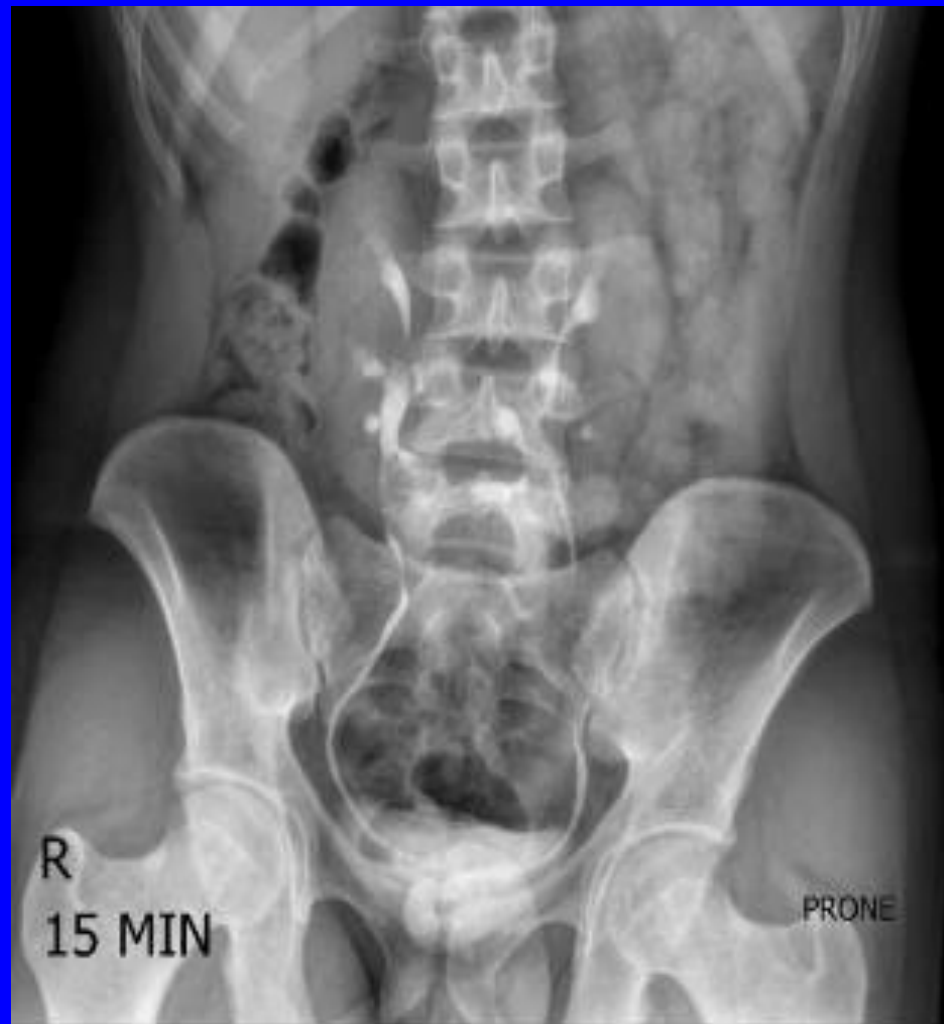

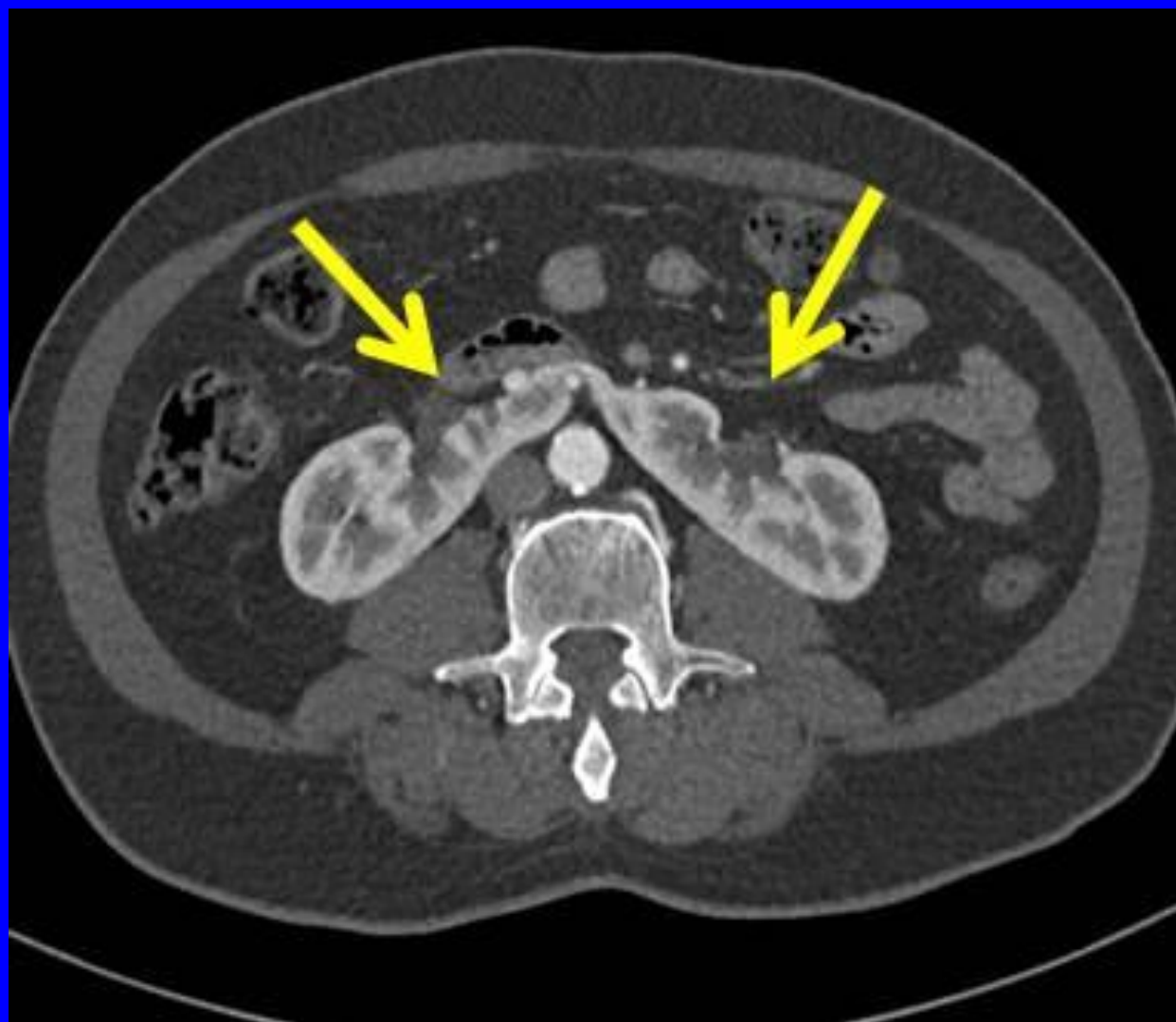

Horse shoe kidneys

Case 2



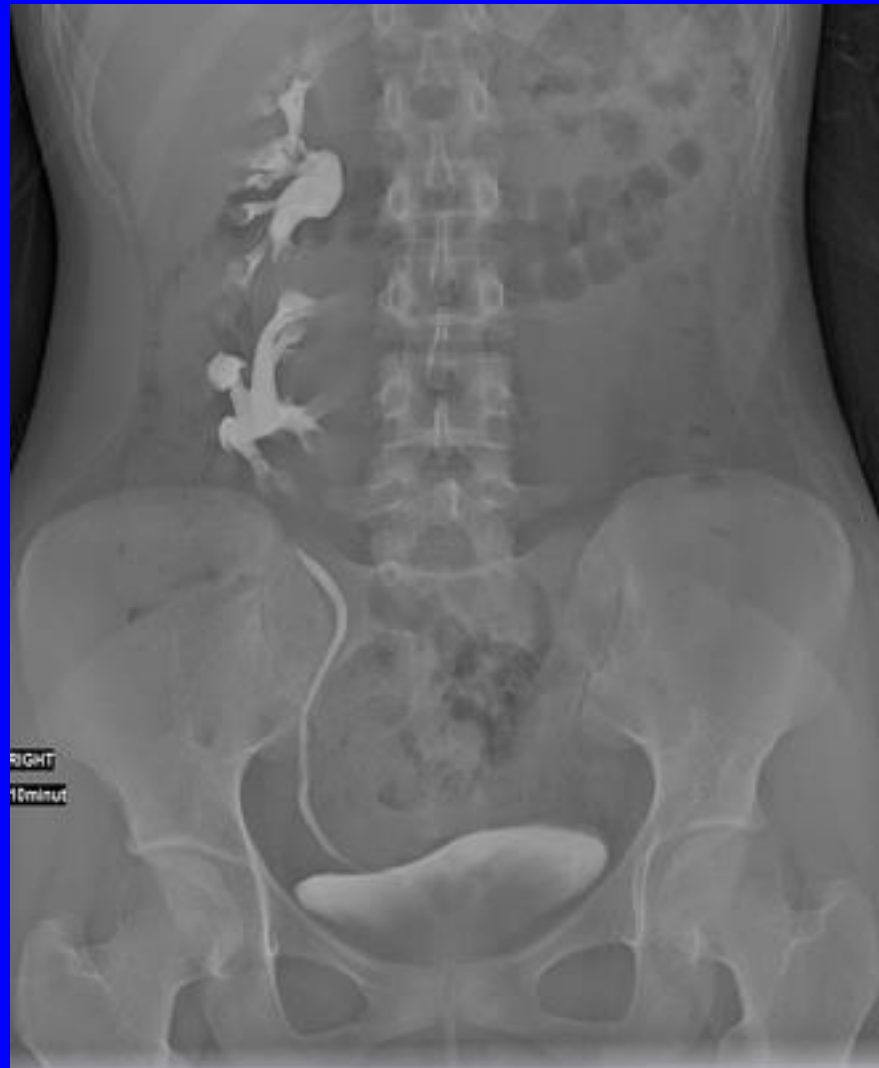

Crossed fused ectopic
left kidney

Case 3



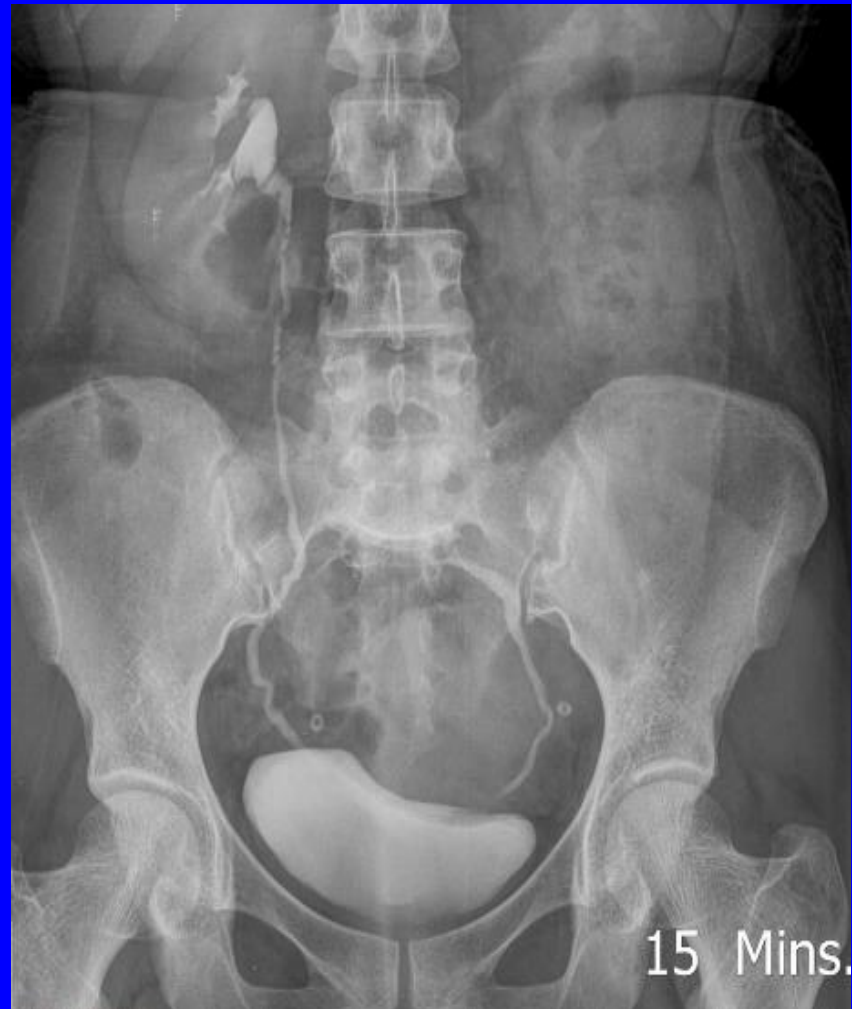

Ectopic pelvic left
kidney

Case 4



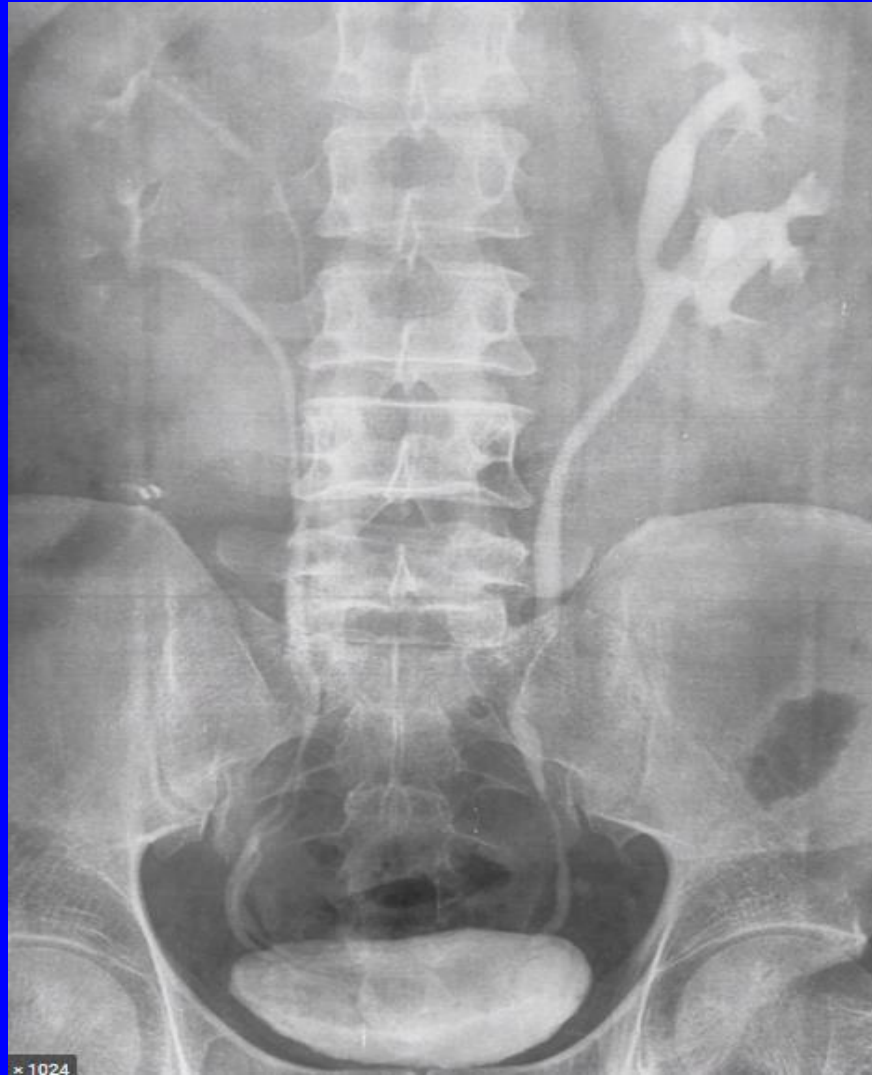

Bilateral duplex kidney

Case 5



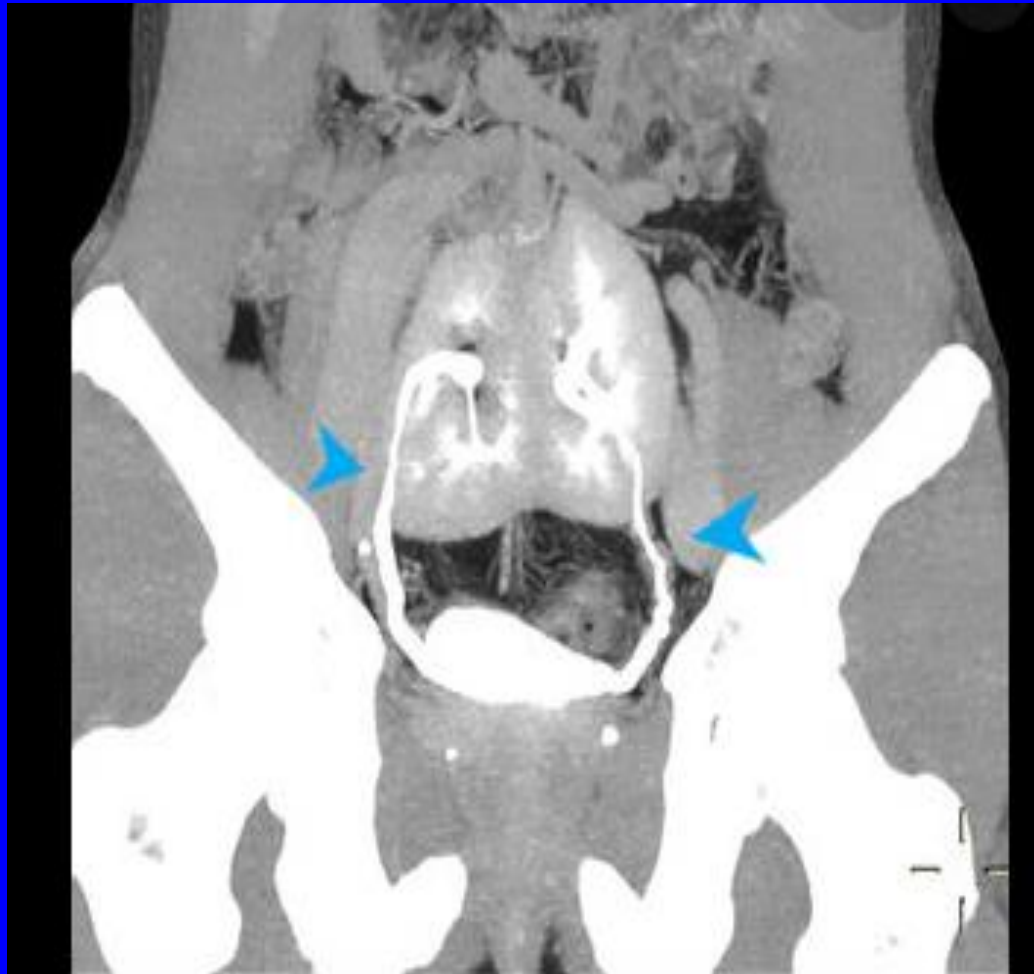

Pancake kidney

Case 6



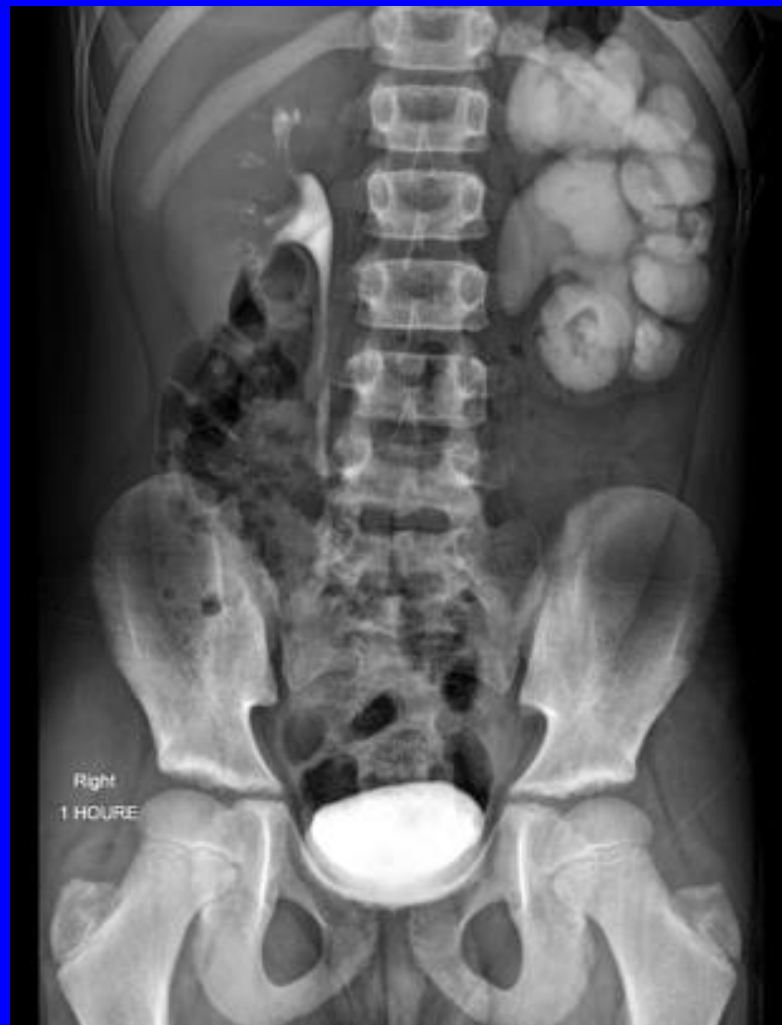

Pelviureteric junction obstruction

Case 7



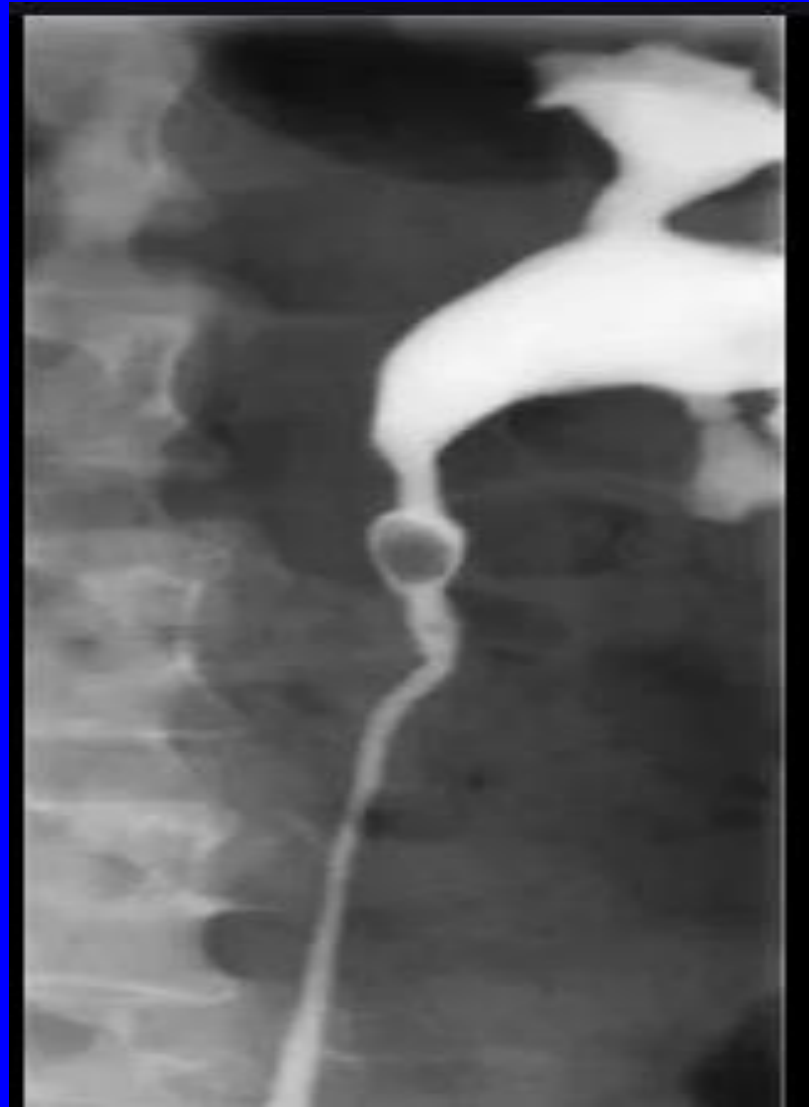

Hydronephrosis secondary
to ureteric stone

Case 8

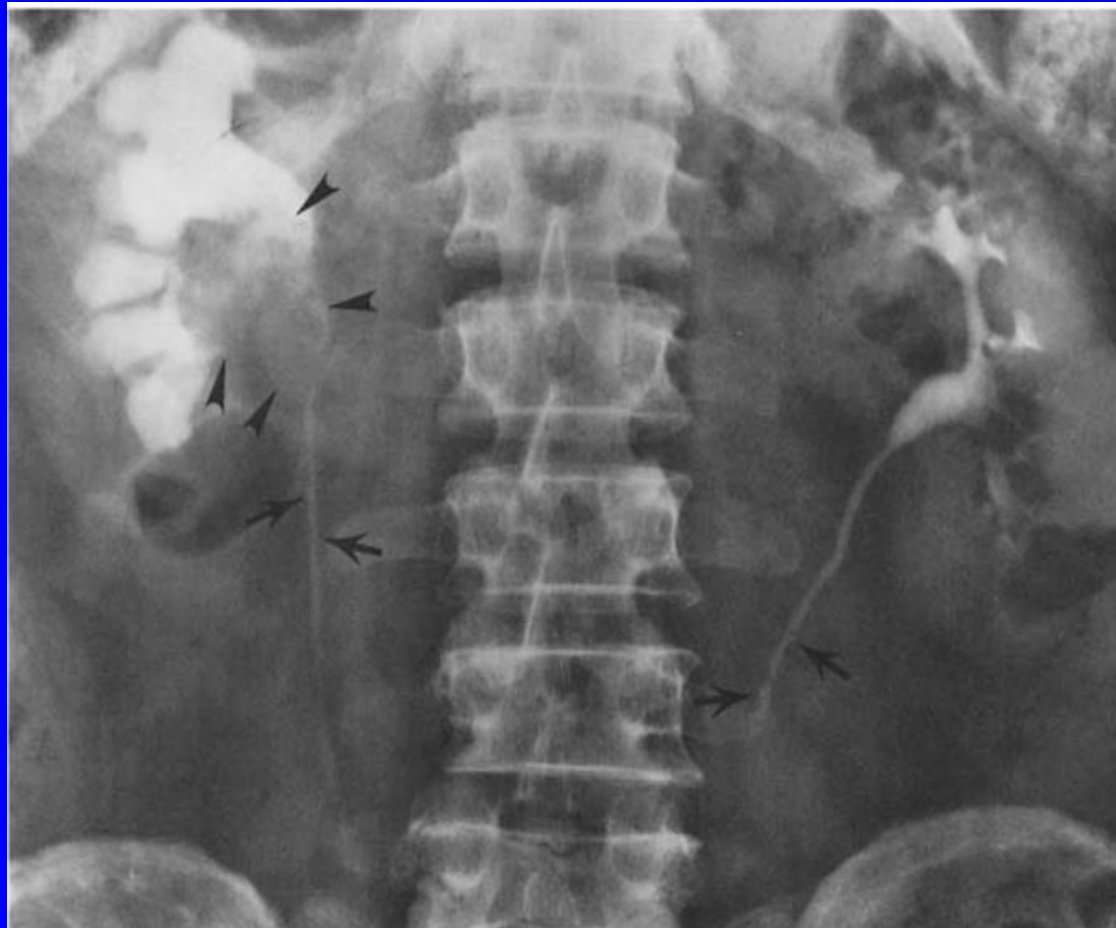

Transitional cell
carcinoma renal pelvis

Case 9



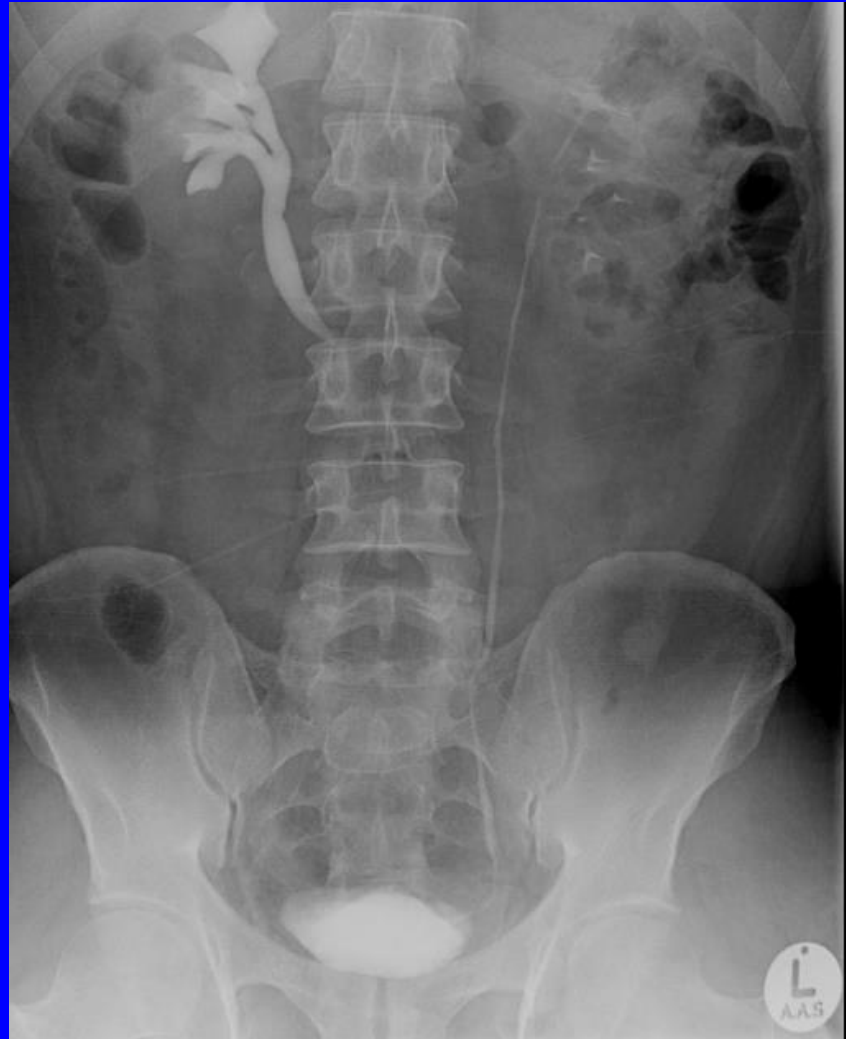

Circumcaval ureter



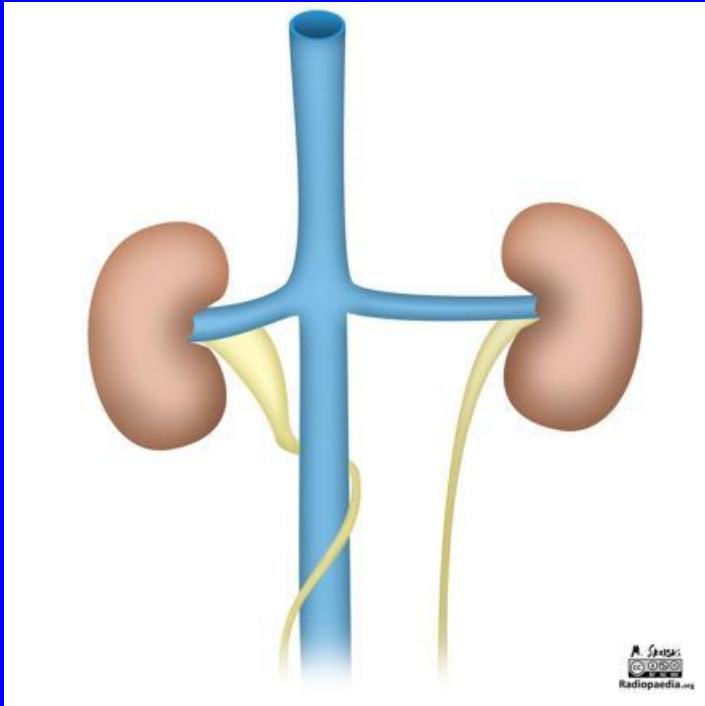

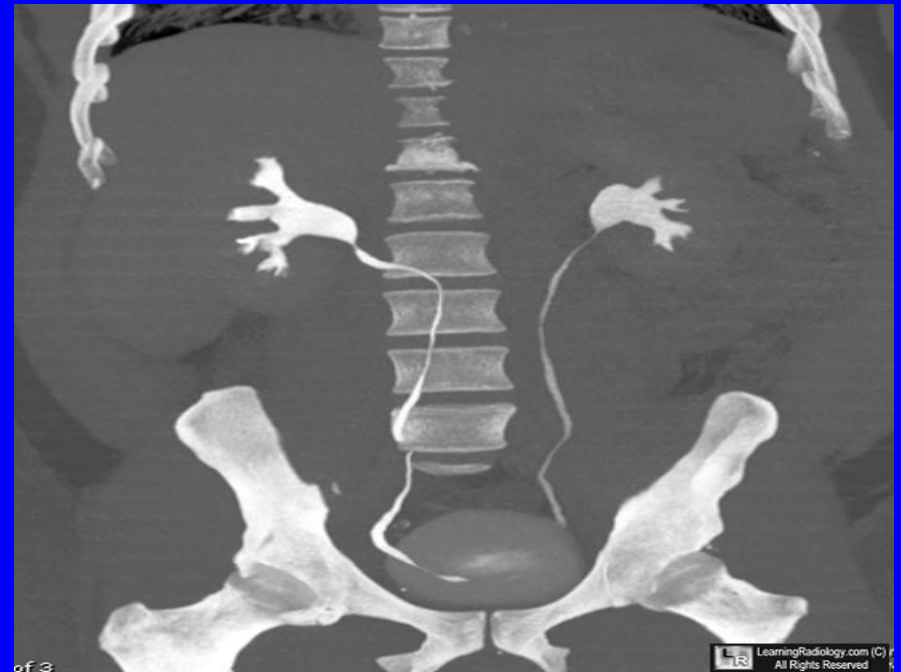

Case 10



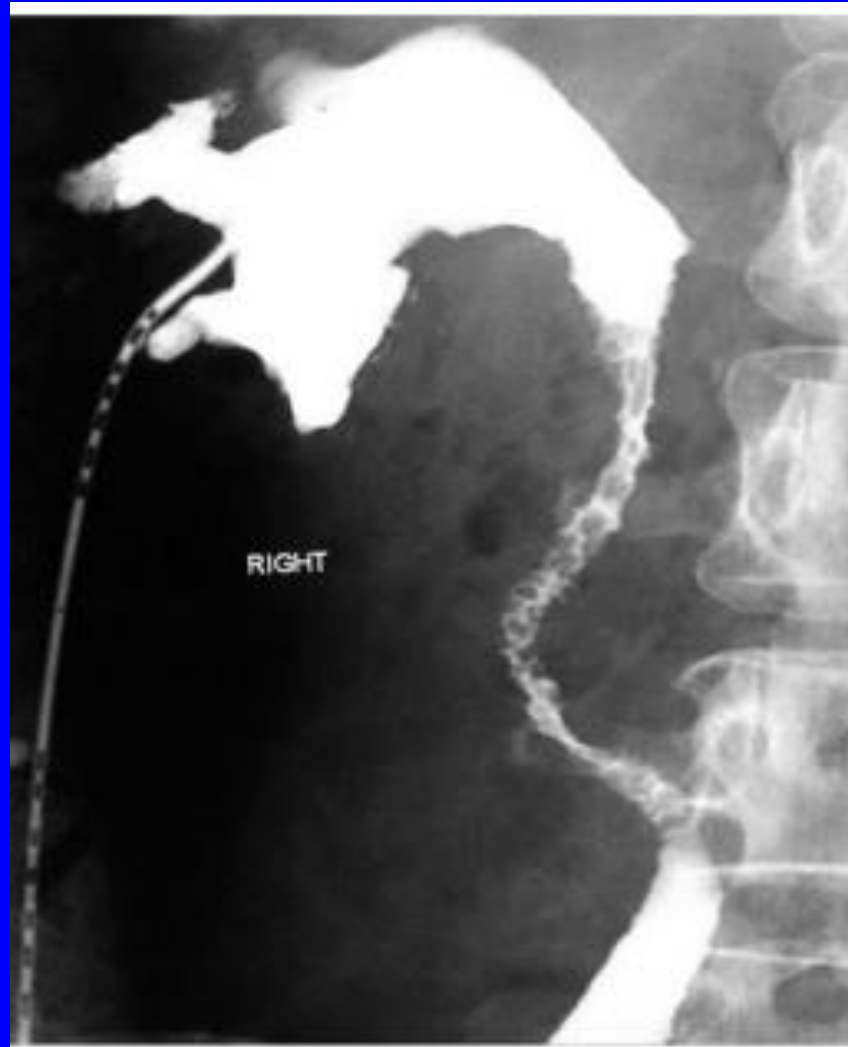

Ureteritis cystica

Case 11



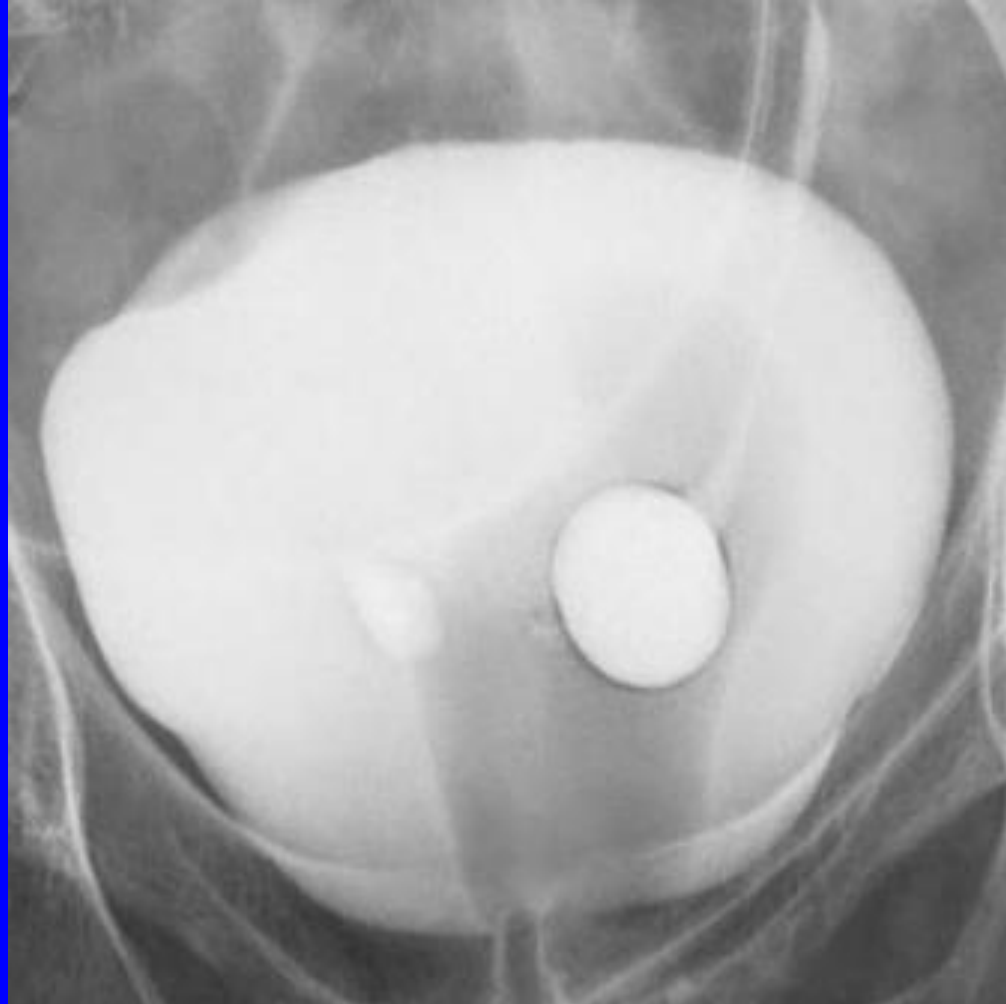

Bilateral ureterocele

Case 12



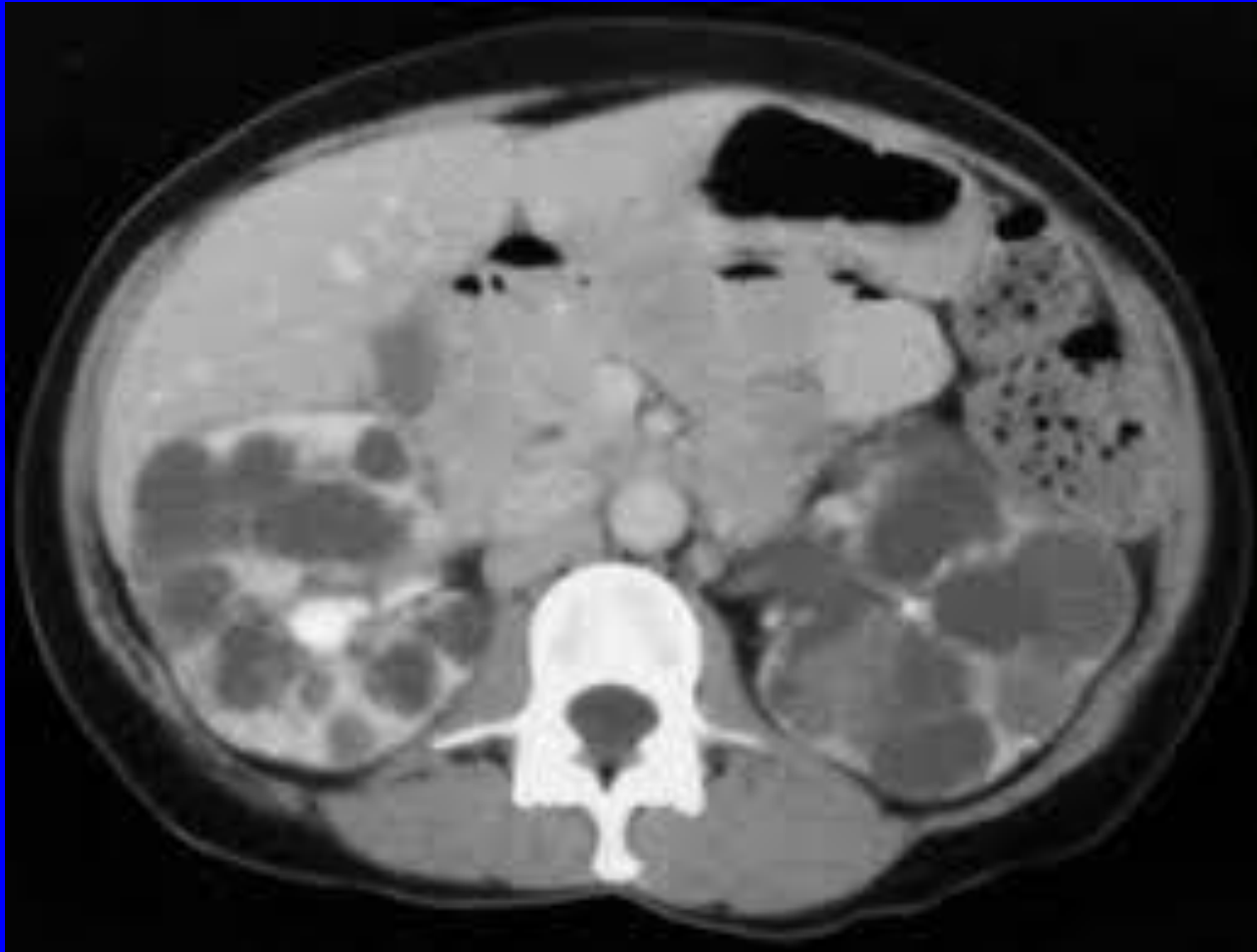

polycystic kidney
disease

Case 13



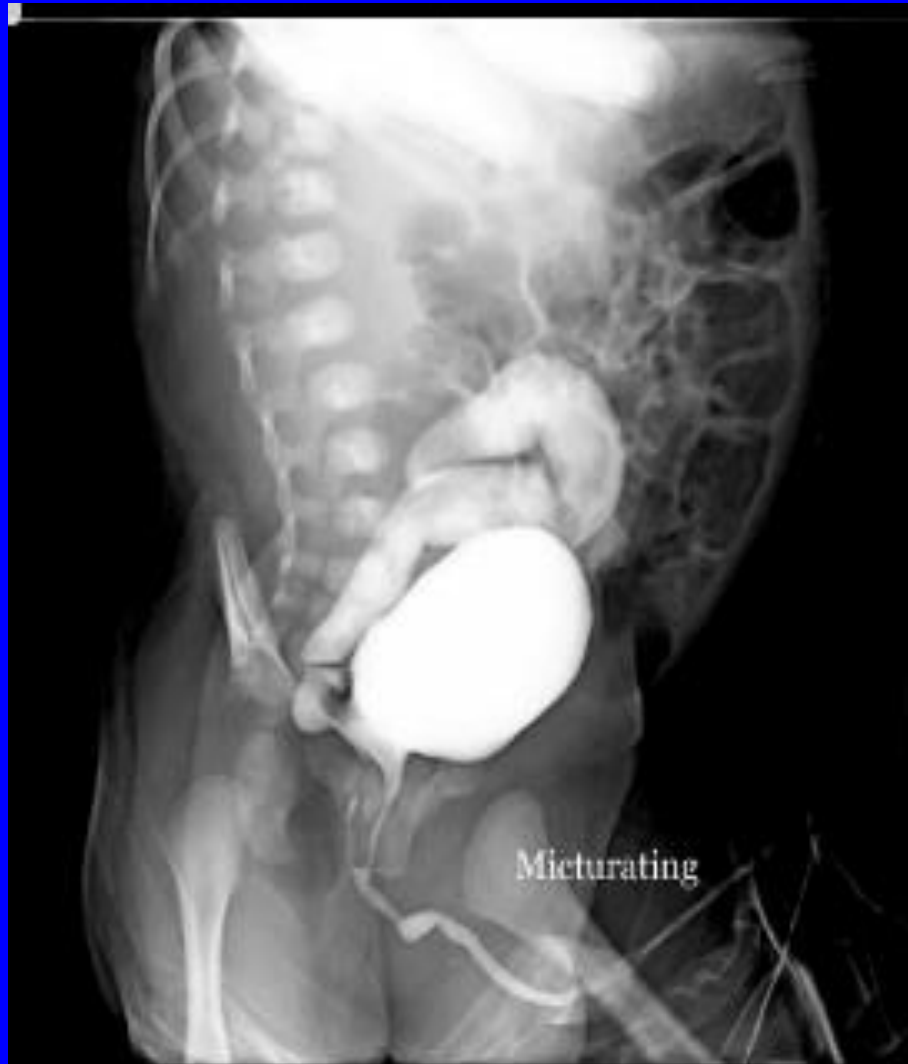

Colo-vesical fistula

Case 14



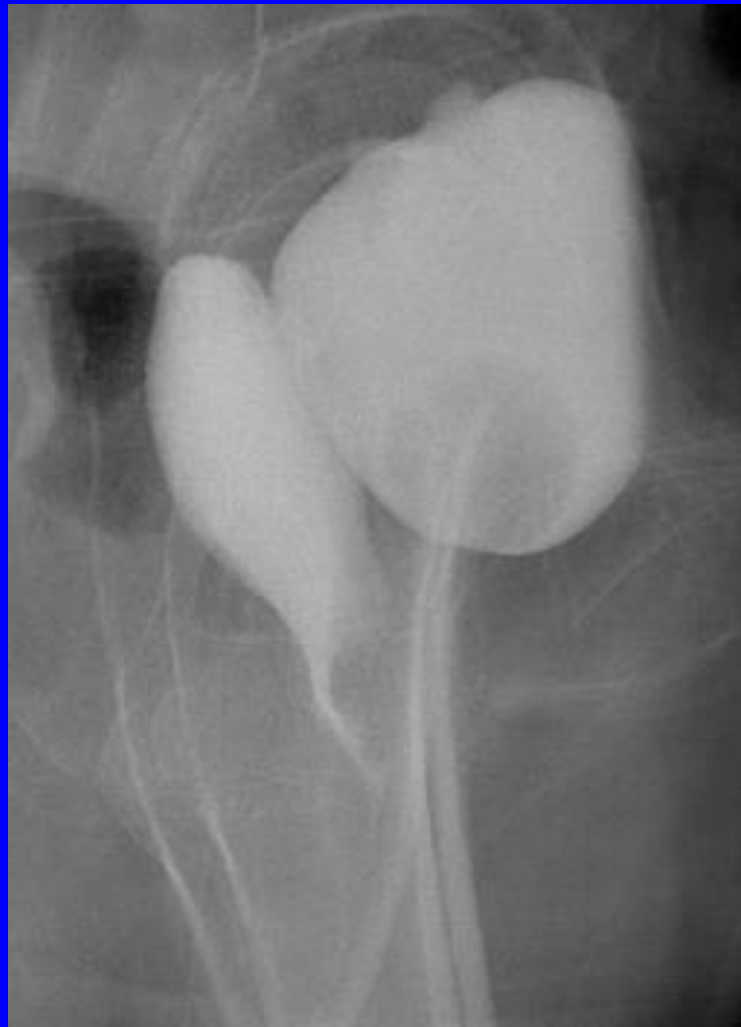

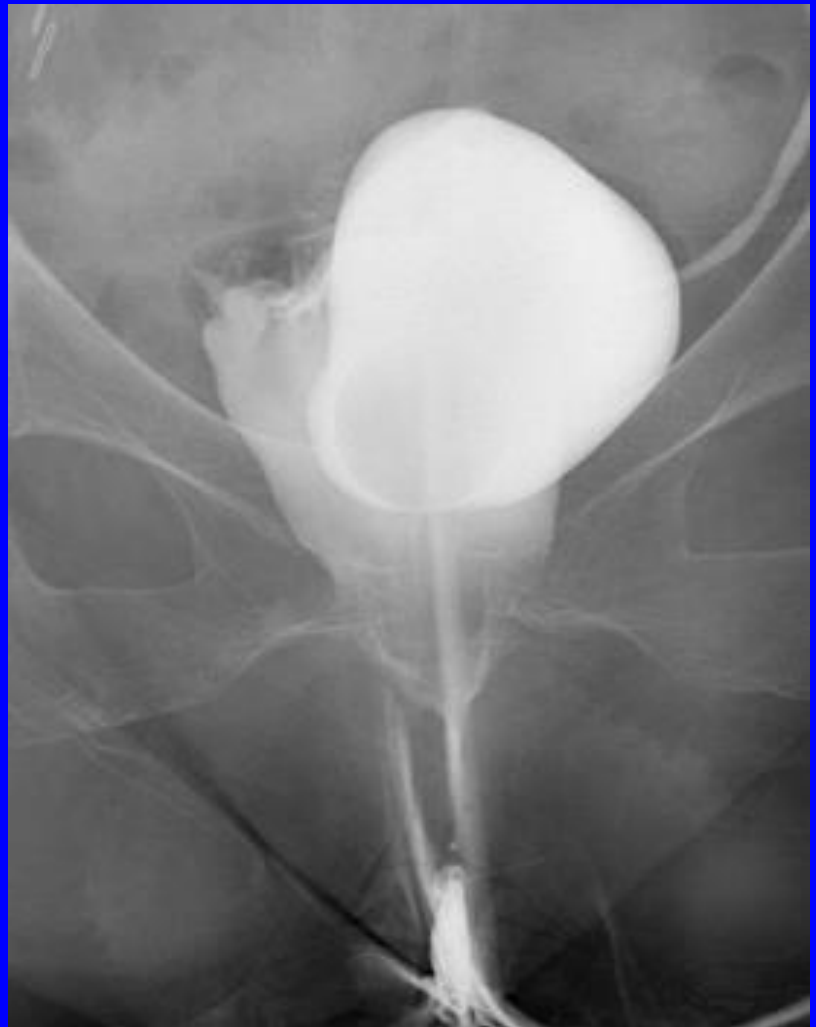

Vesico-vaginal fistula

Case 15



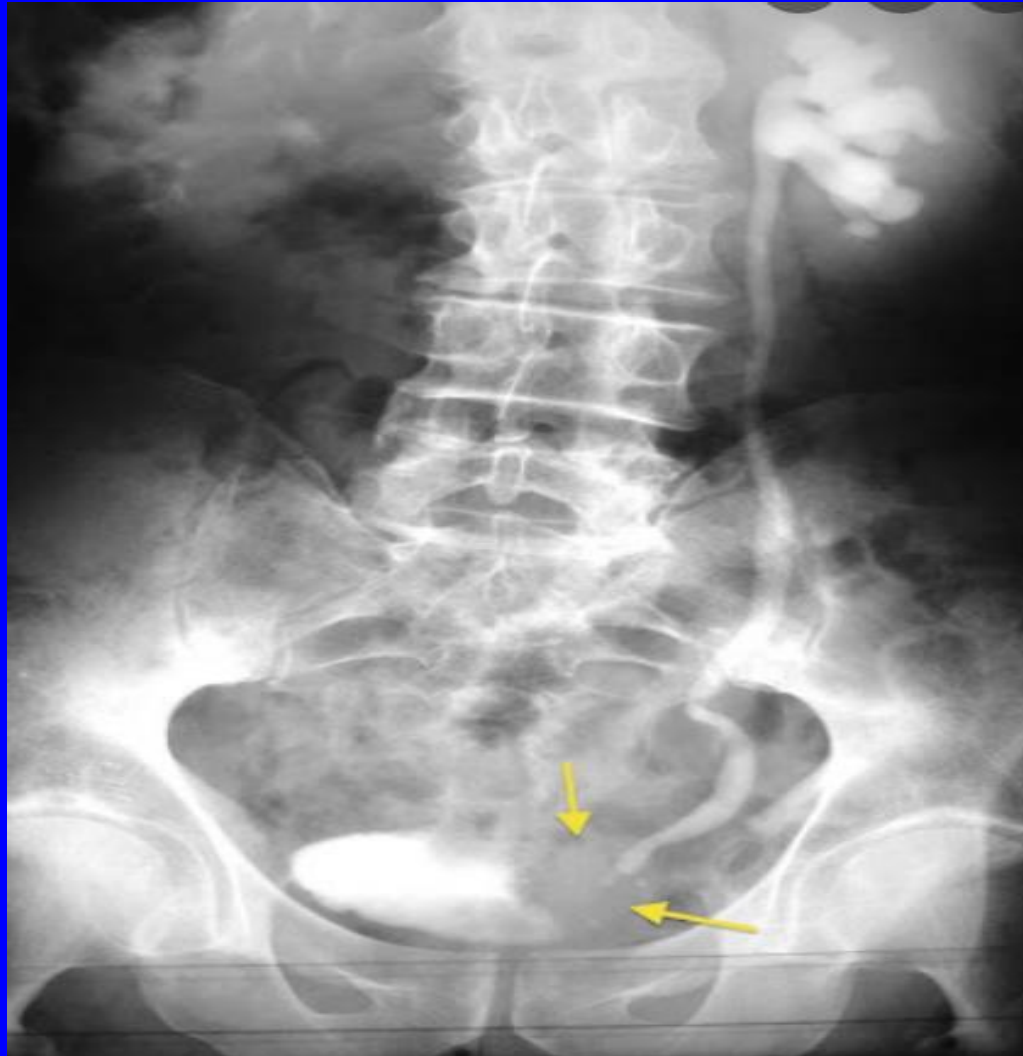

Urinary bladder carcinoma

Case 16



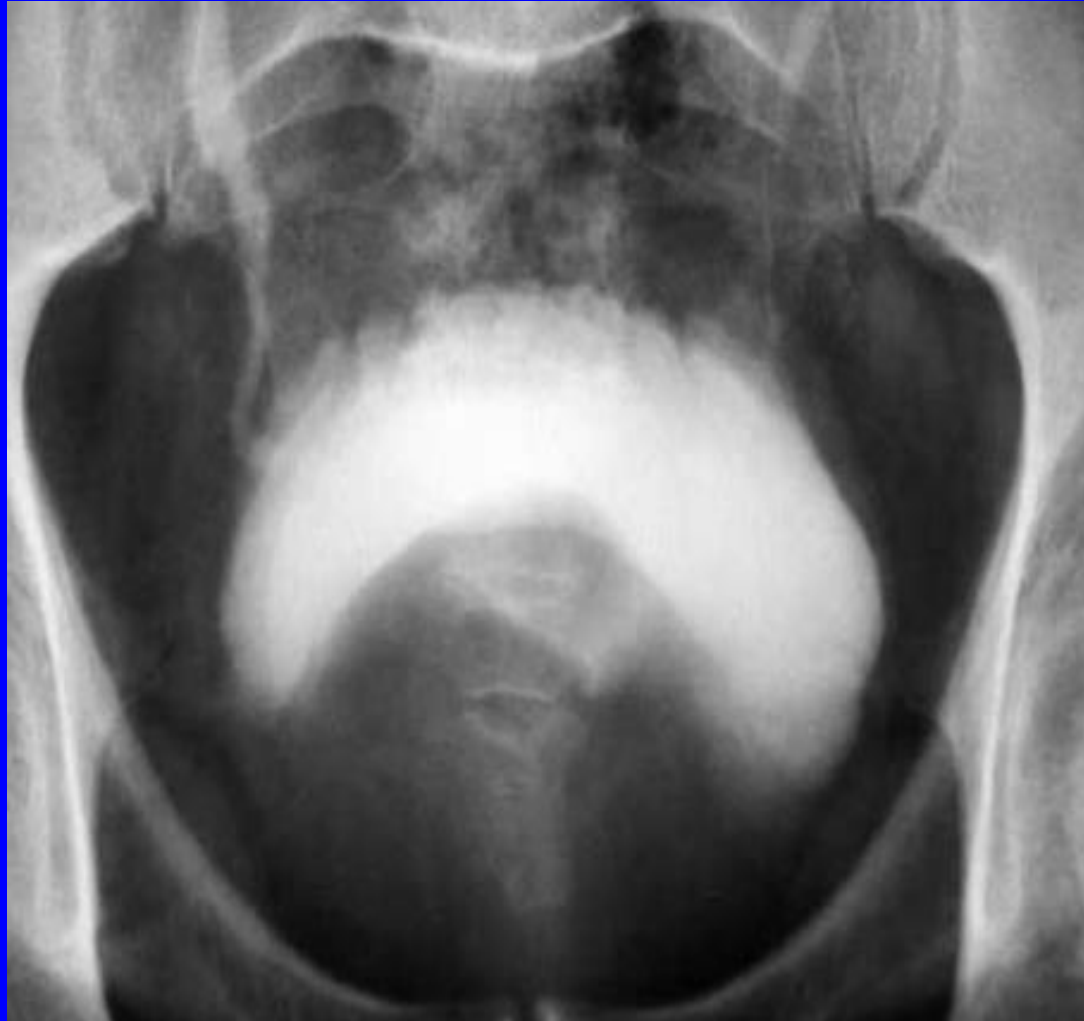

Benign prostatic hyperplasia

Case 17

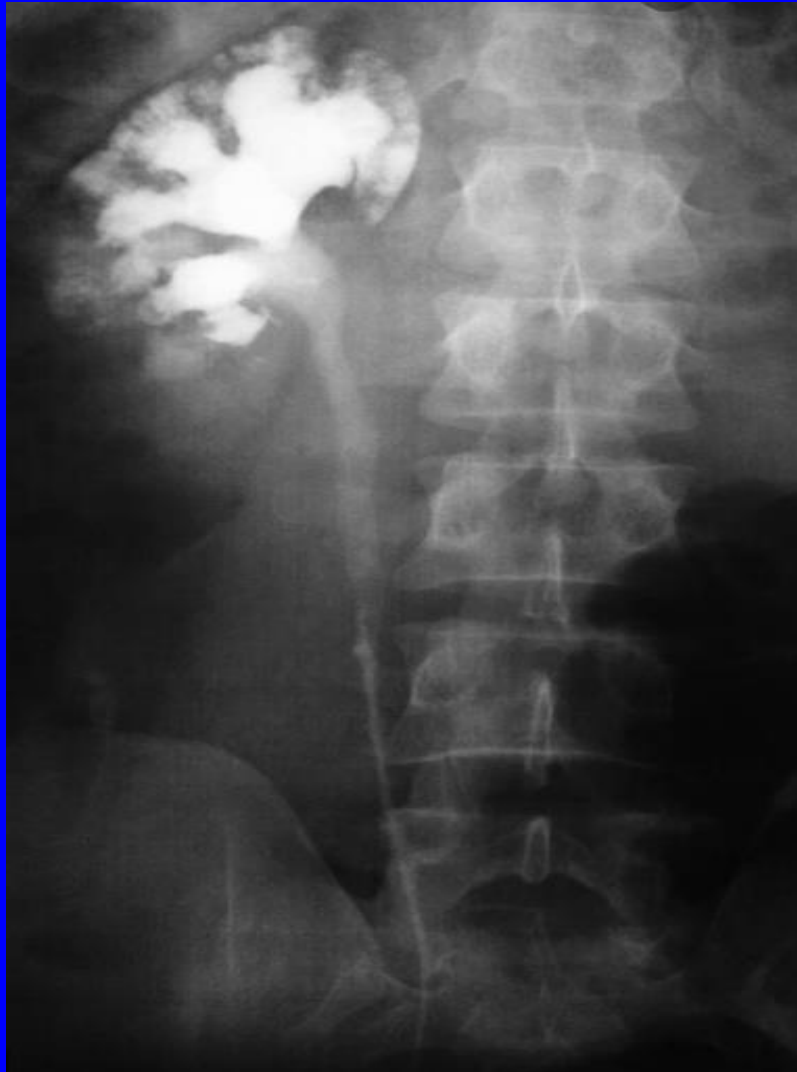

Medullary sponge kidney
I.e. similar to sponge

Case 18



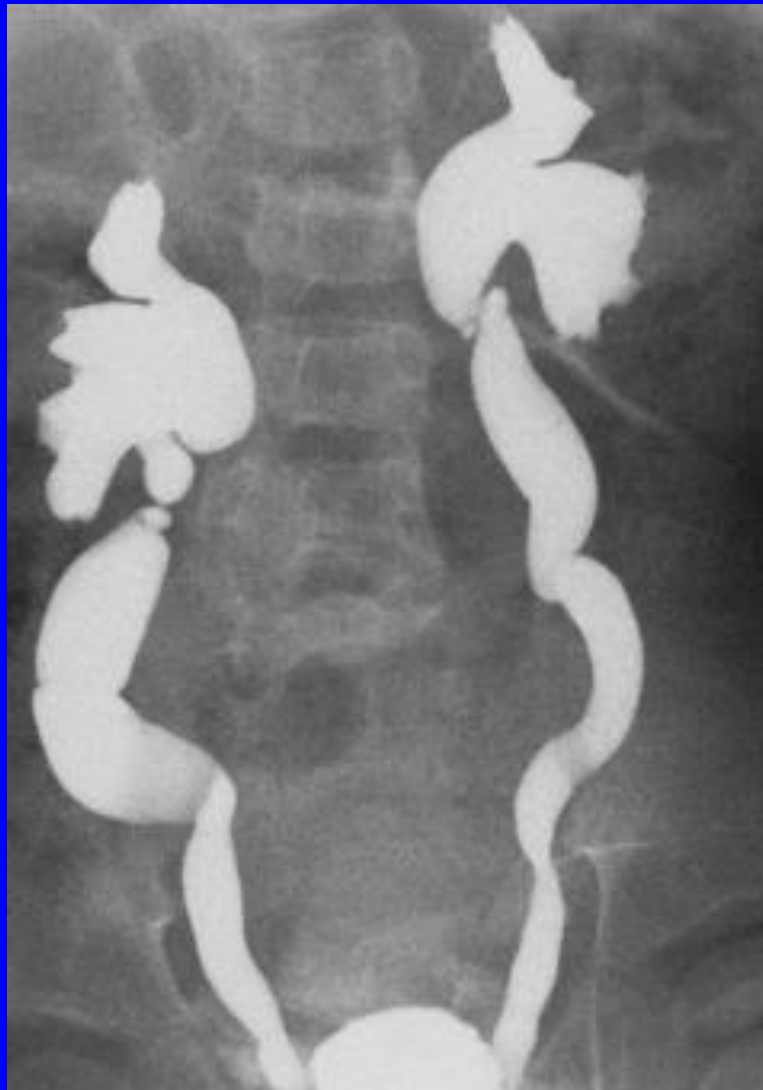

Bilateral grade V vesico-
ureteric reflux



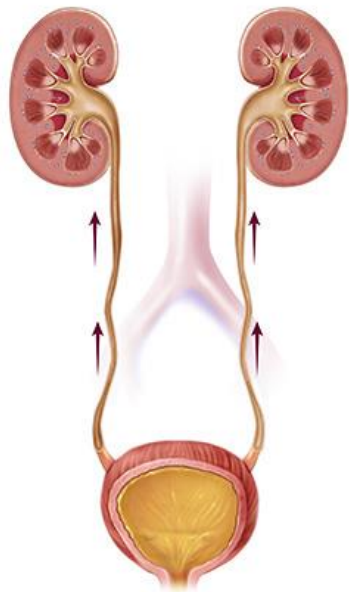

Normal



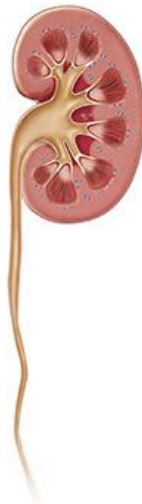

Grade I
Into nondilated ureter



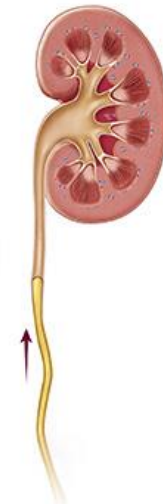

Grade II
Into nondilated ureter,
pelvis and calyces



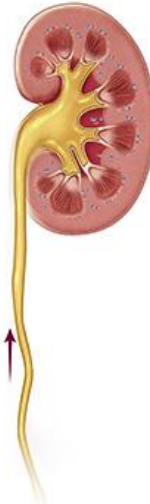

Grade III
Mild to moderate
dilated ureter, pelvis
and calyces, minimal
blunting of fornices



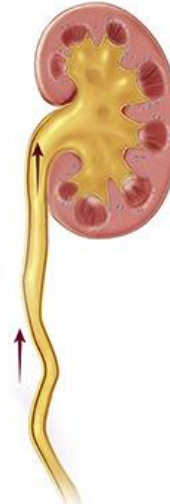

Grade IV
Moderate tortuous
ureter, dilation of
pelvis and calyces



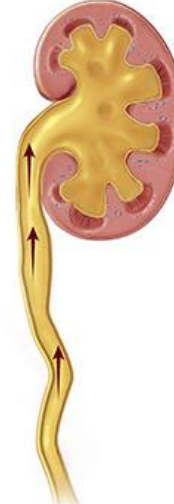

Grade V
Gross ureteral dilation
and tortuosity,
pelvis and calyces,
loss of papillary impressions

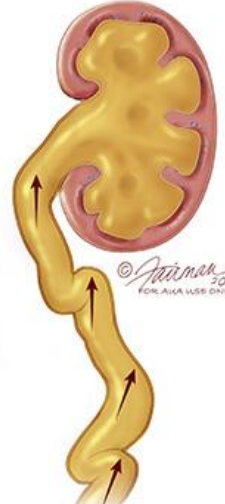

Case 19



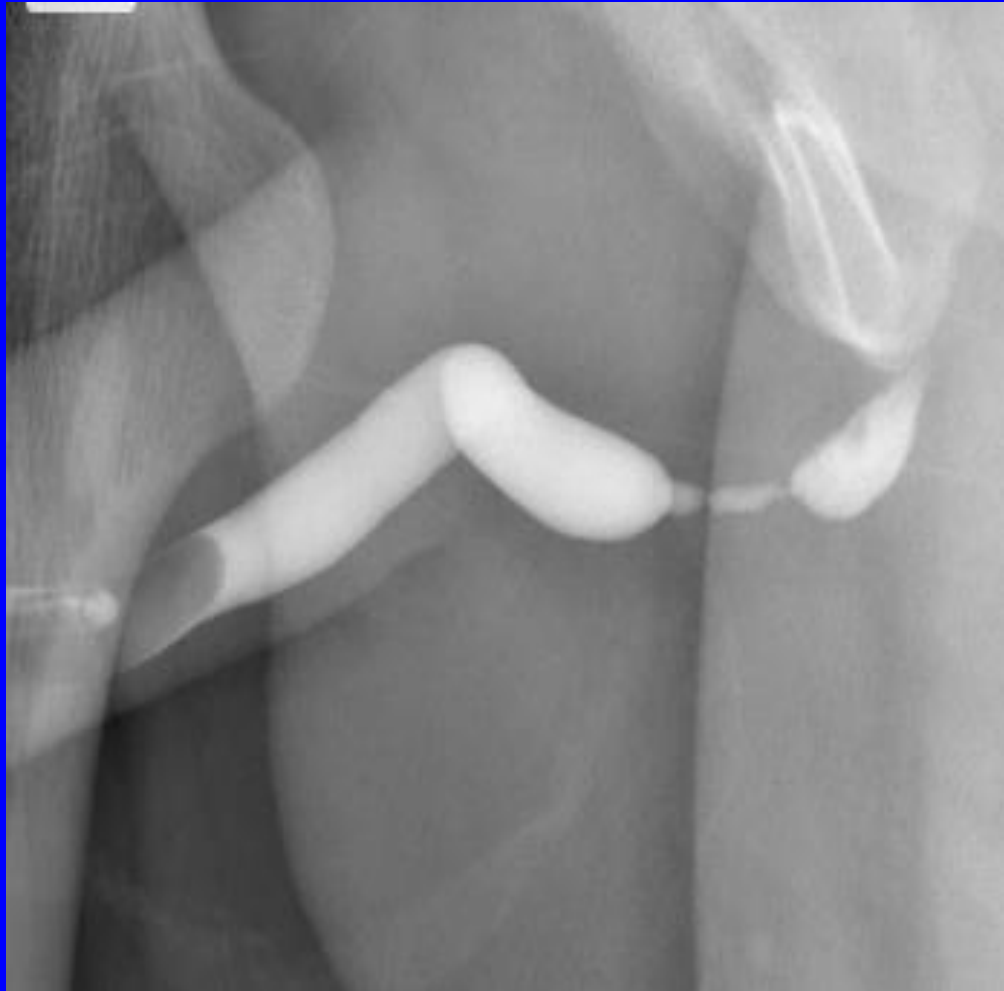

Urethral stricture

Case 20



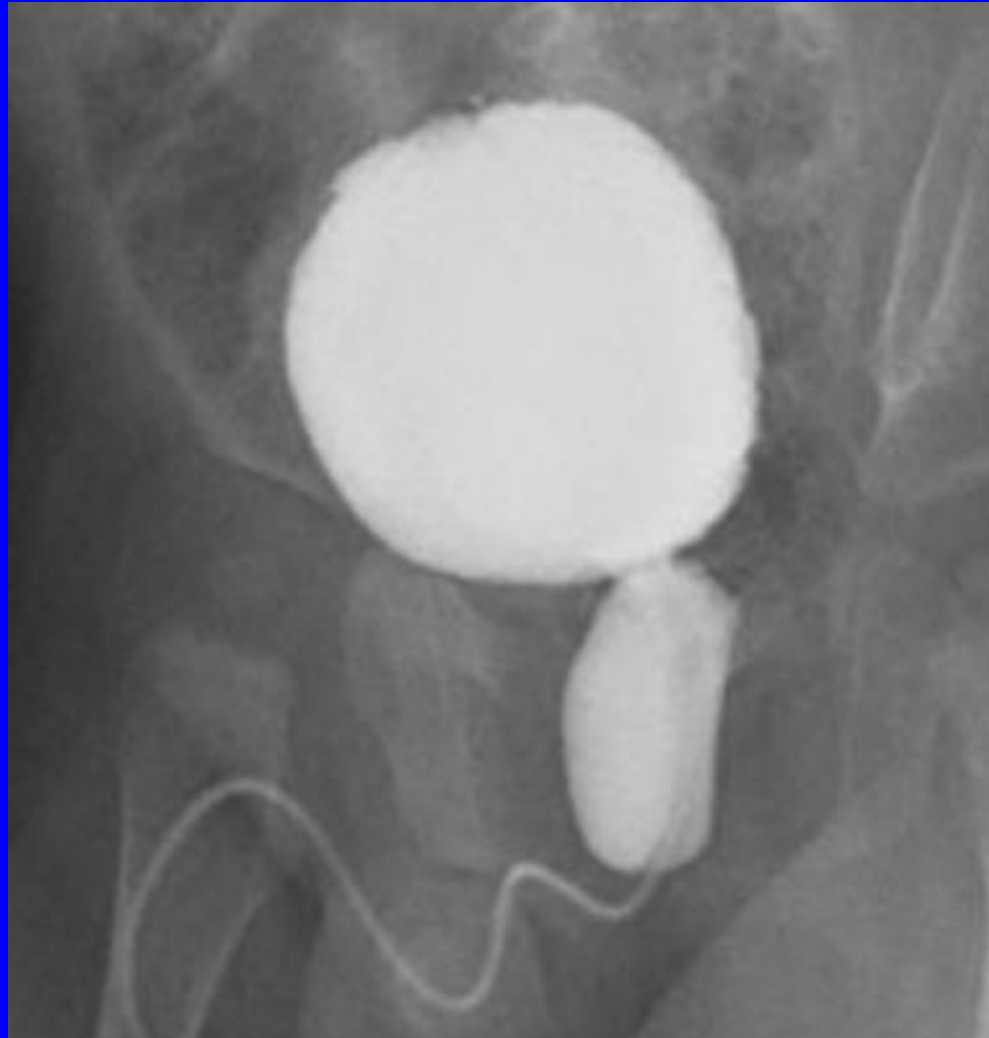

Posterior urethral valve

Posterior urethral valves (PUVs), also referred as congenital obstructing posterior urethral membranes: are the most common congenital obstructive lesion of the urethra and a common cause of obstructive uropathy in infancy.

Case 21



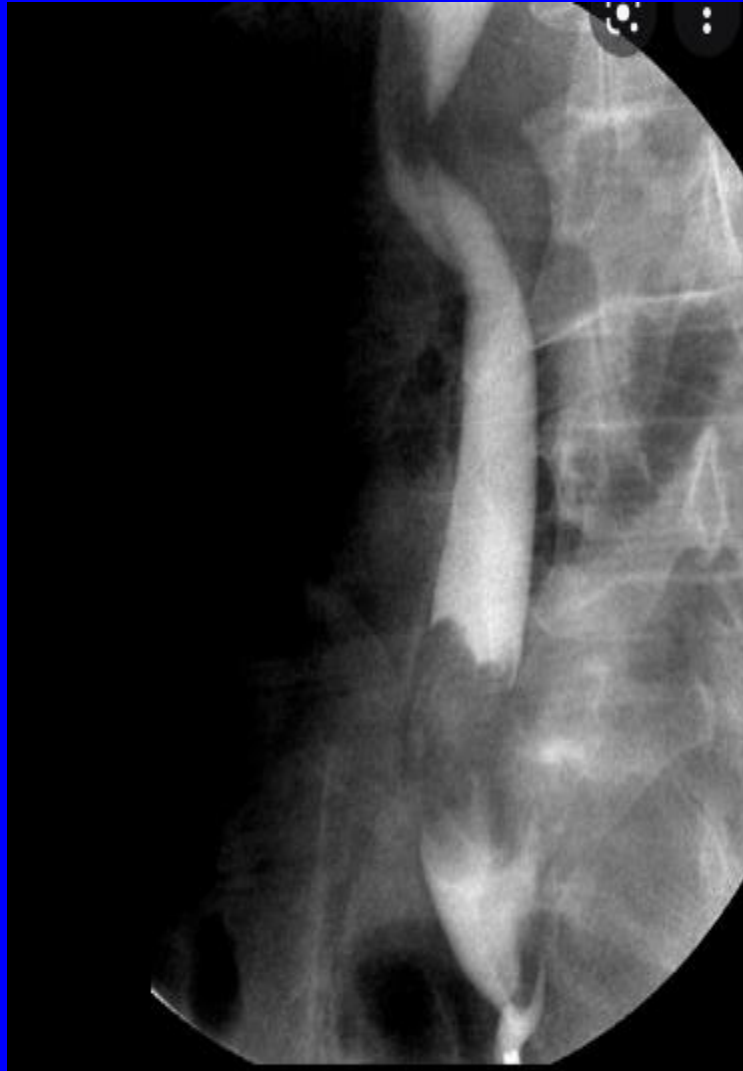

Transitional cell
carcinoma ureter

Case 22



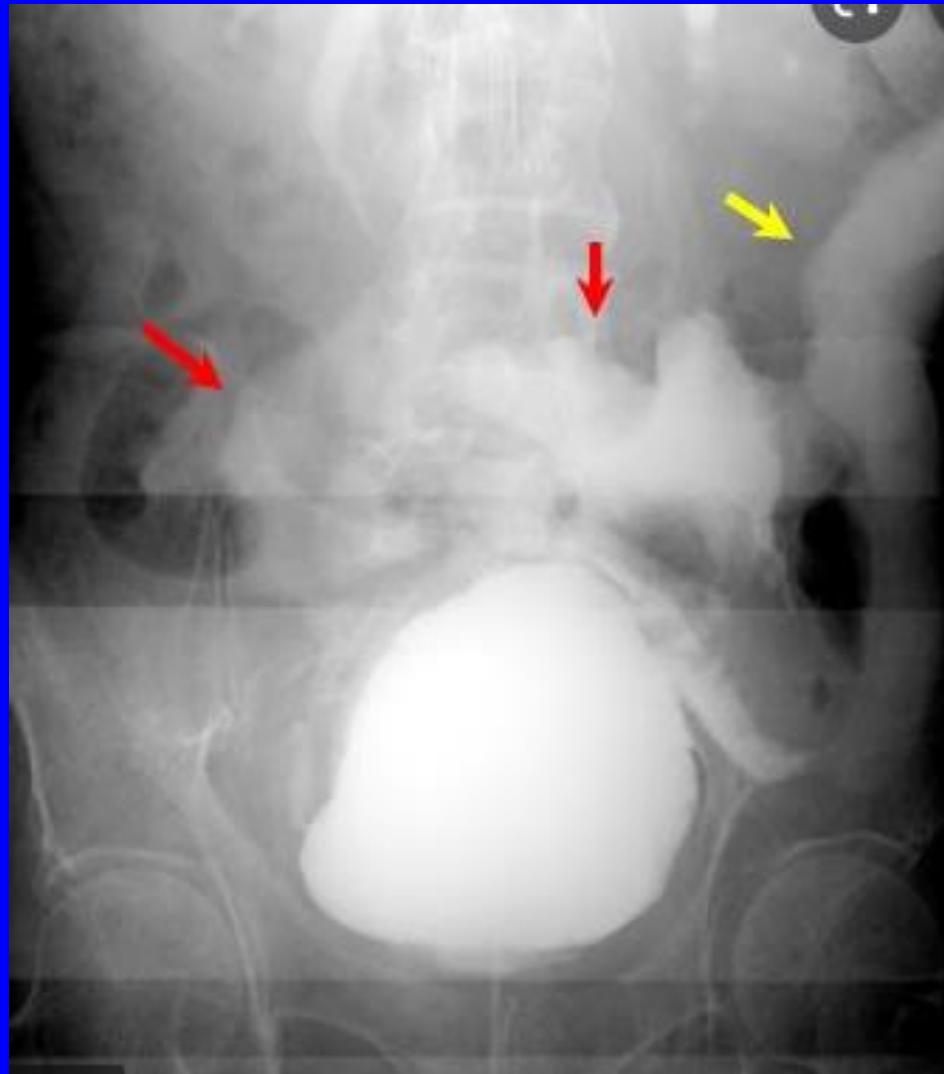

Urinary bladder rupture

Case 23



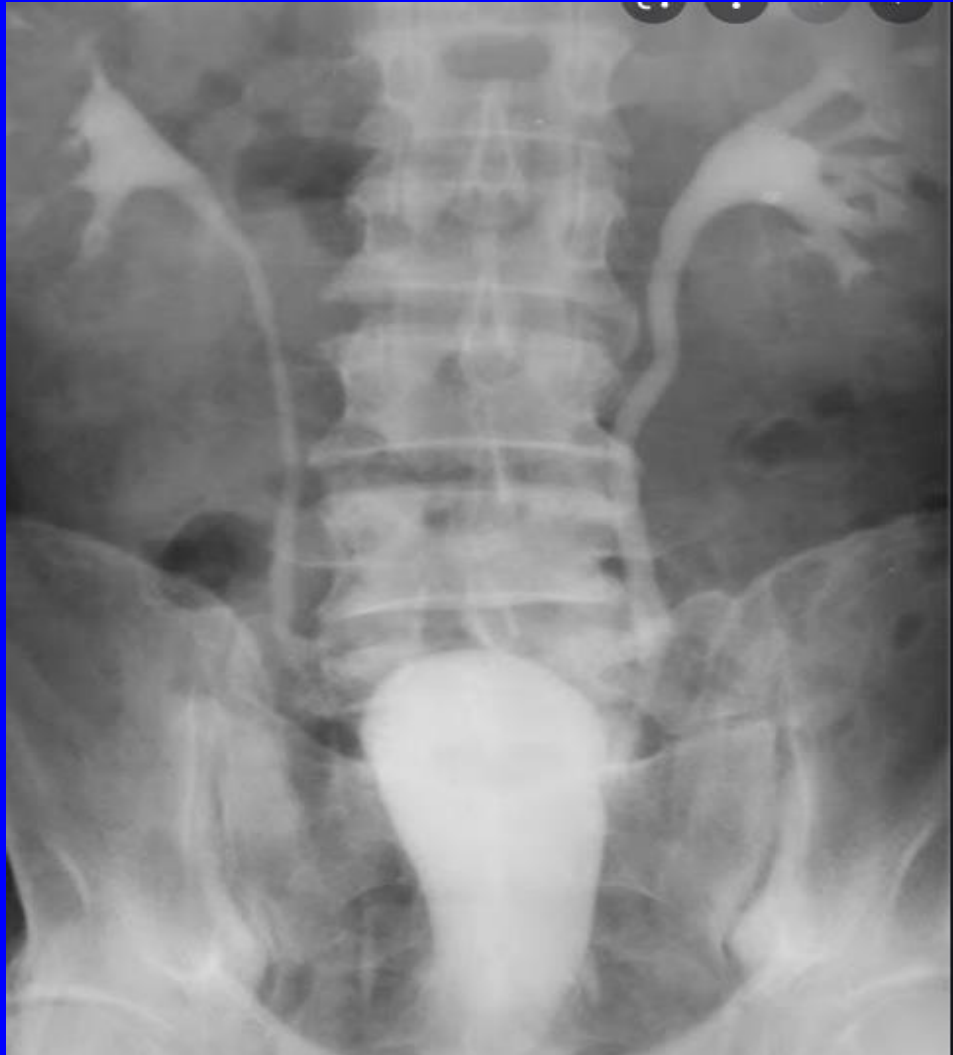

Pelvic lipomatosis

Case 24



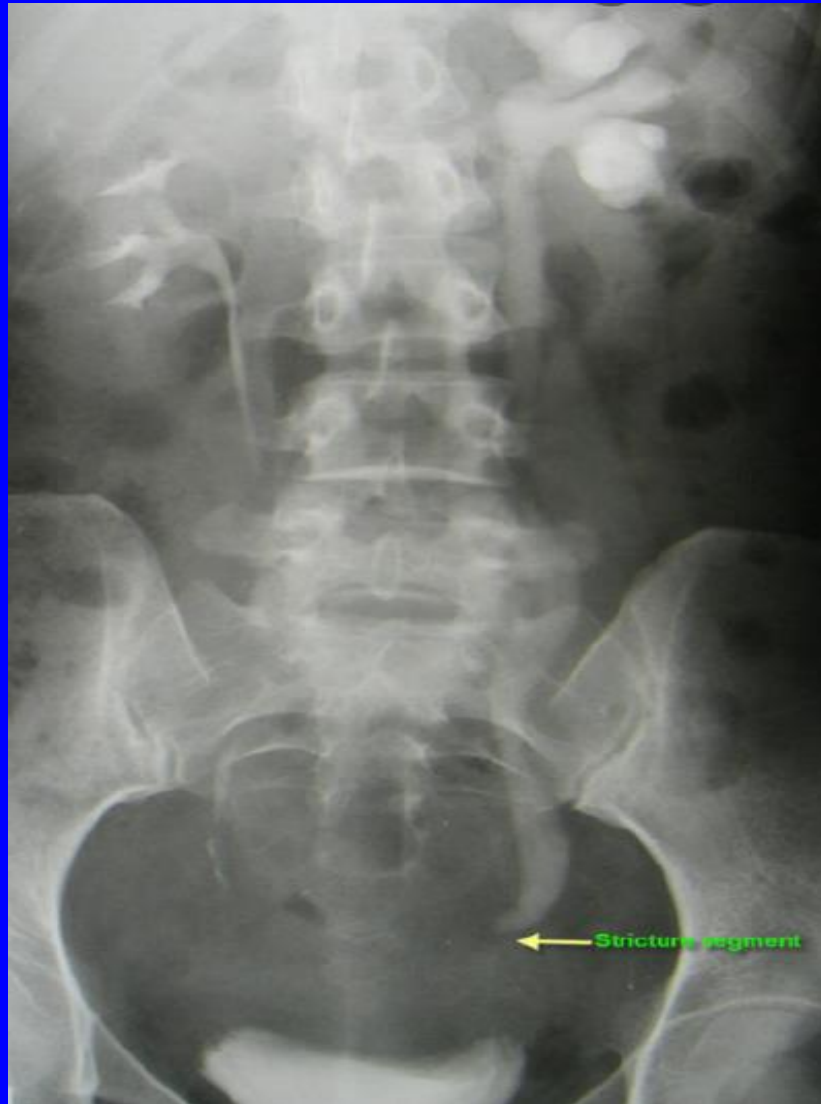

Ureteric stricture

Case 25



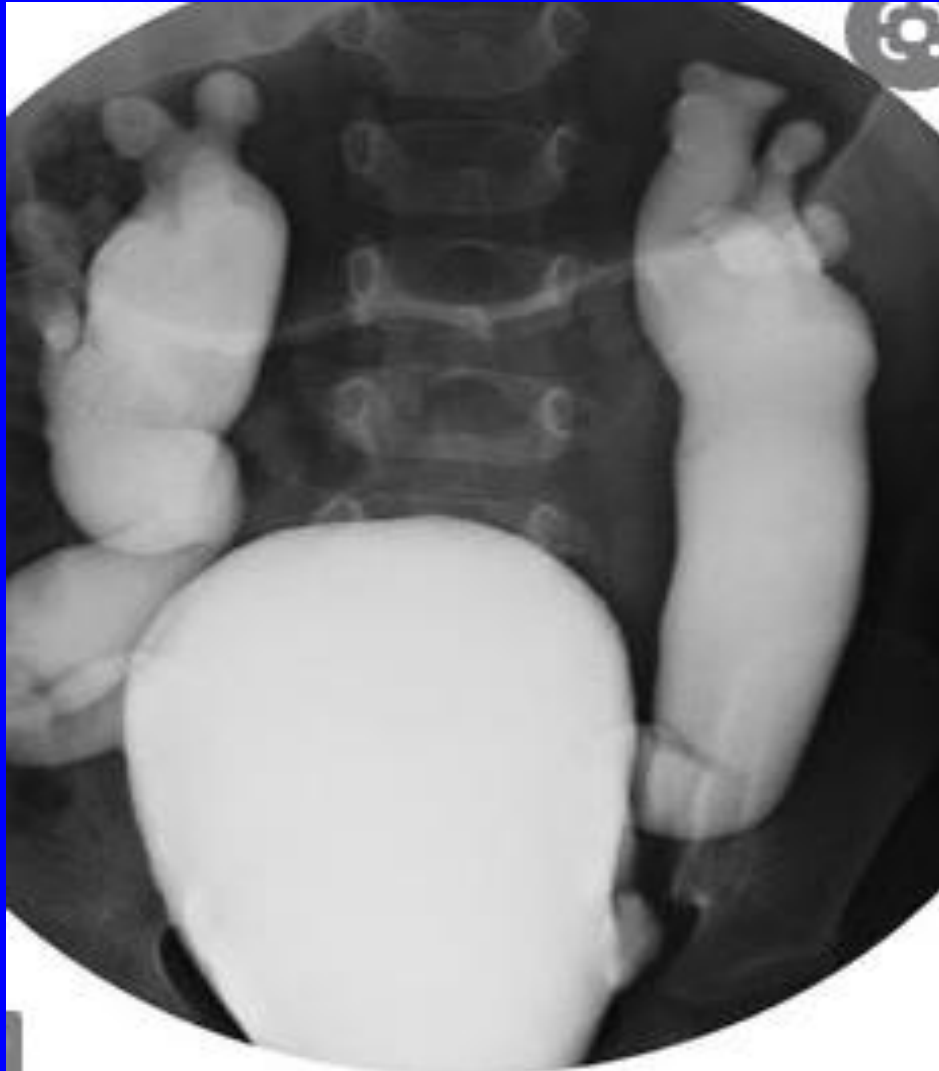

Mega ureter

Case 26



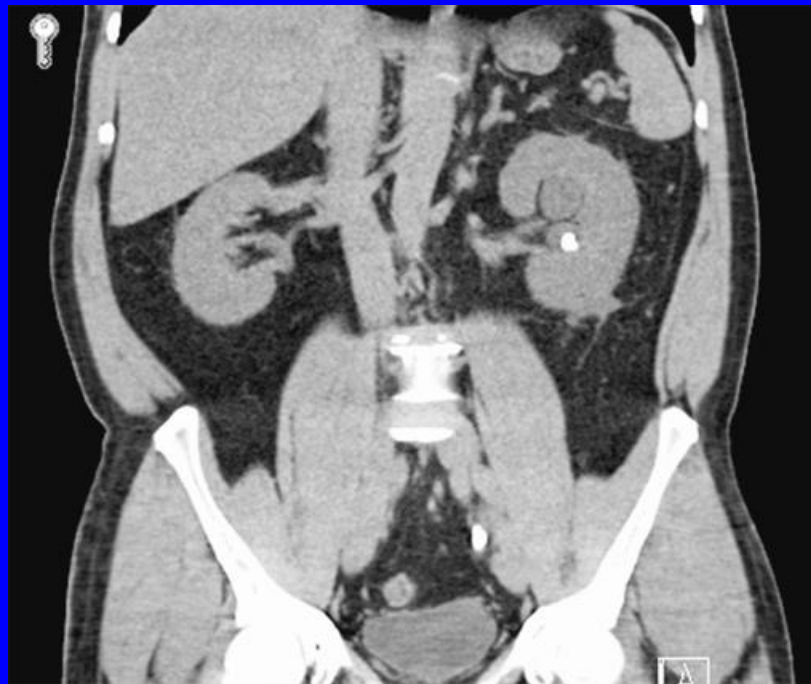

Source: J.L. Jameson, A.S. Fauci, D.L. Kasper, S.L. Hauser, D.L. Longo, J. Loscalzo: Harrison's Principles of Internal Medicine, 20th Edition
Copyright © McGraw-Hill Education. All rights reserved.

Renal stone

Case 27 (male)

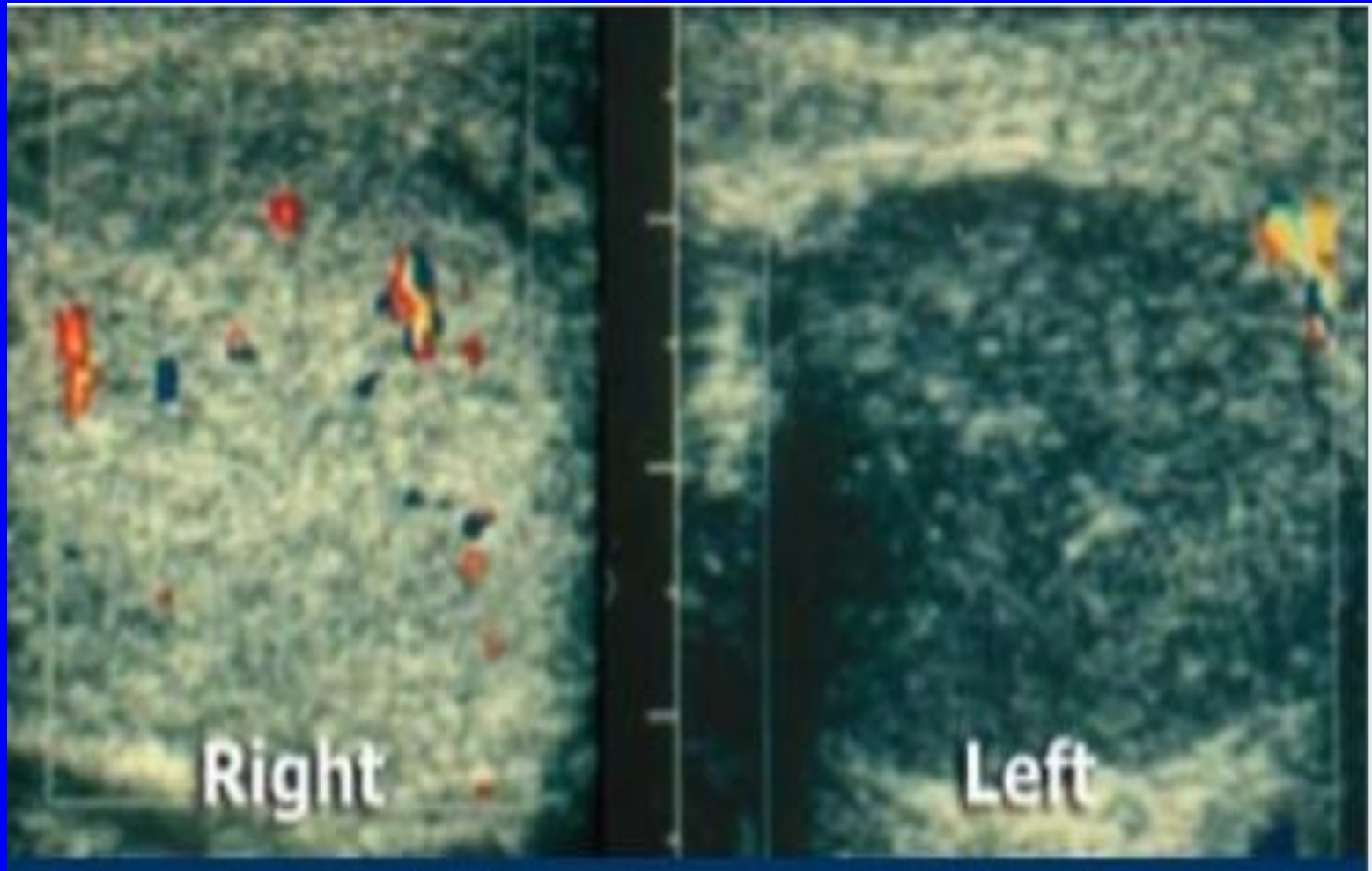

testicular torsion

Case 28



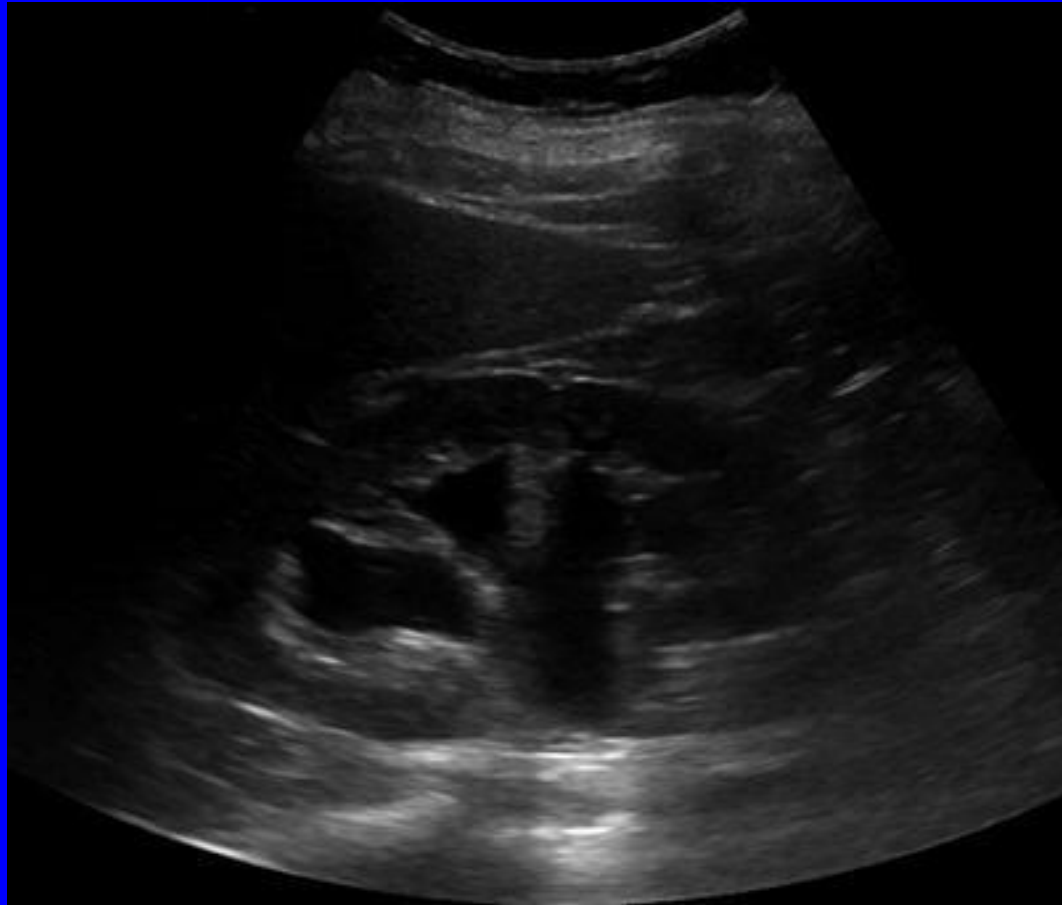

hydronephrosis



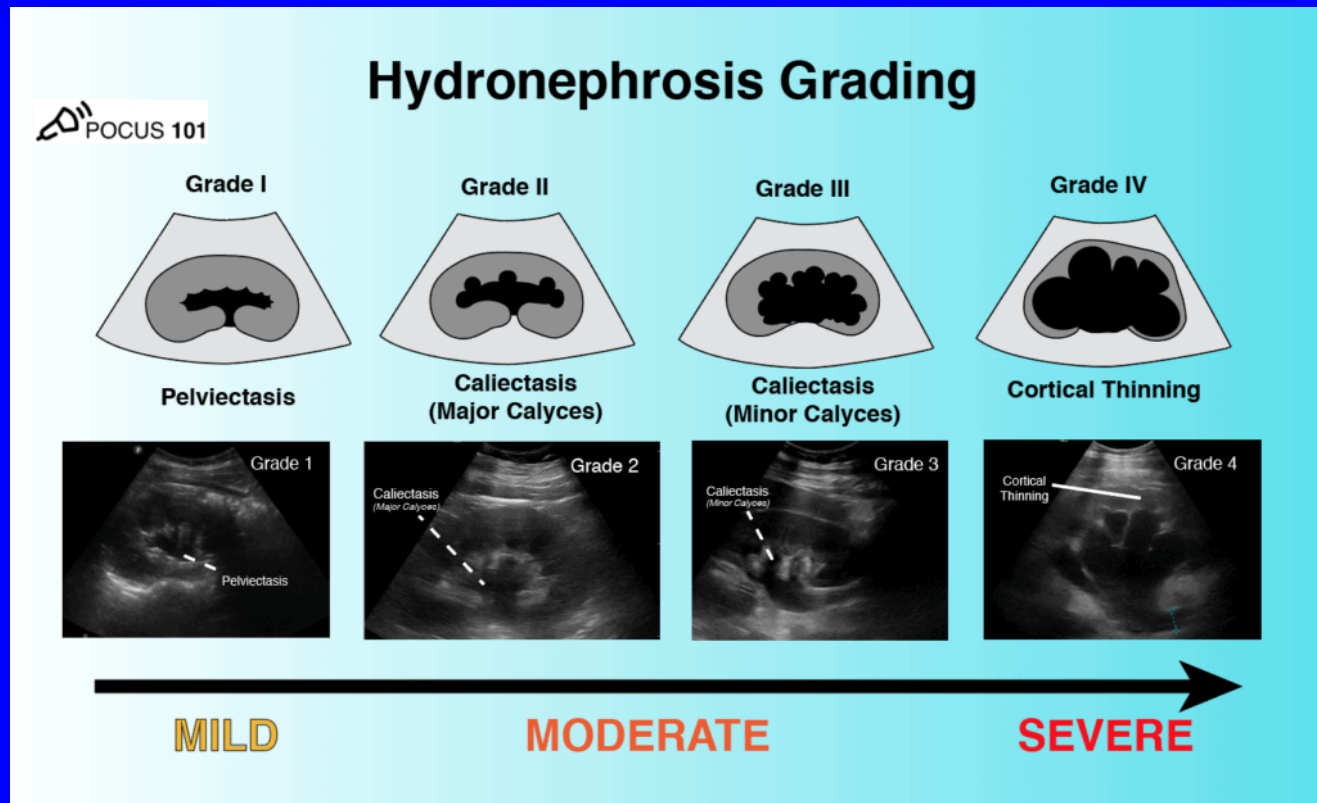

case 29



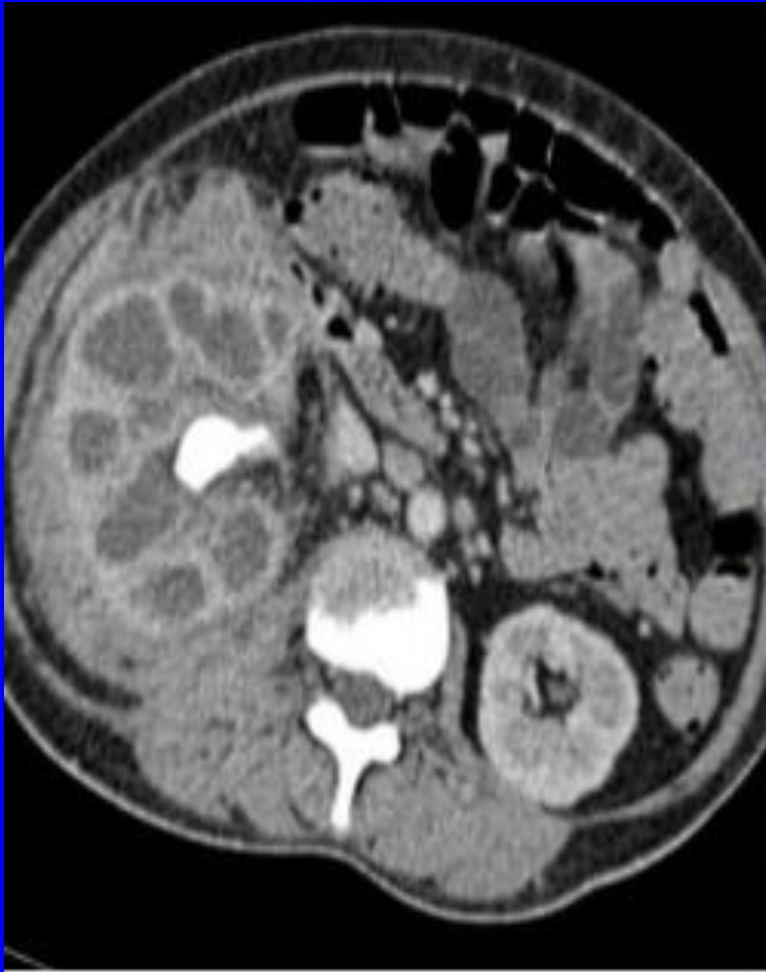

Bear paw sign in
xanthogranulomatous
pyelonephritis

case 30



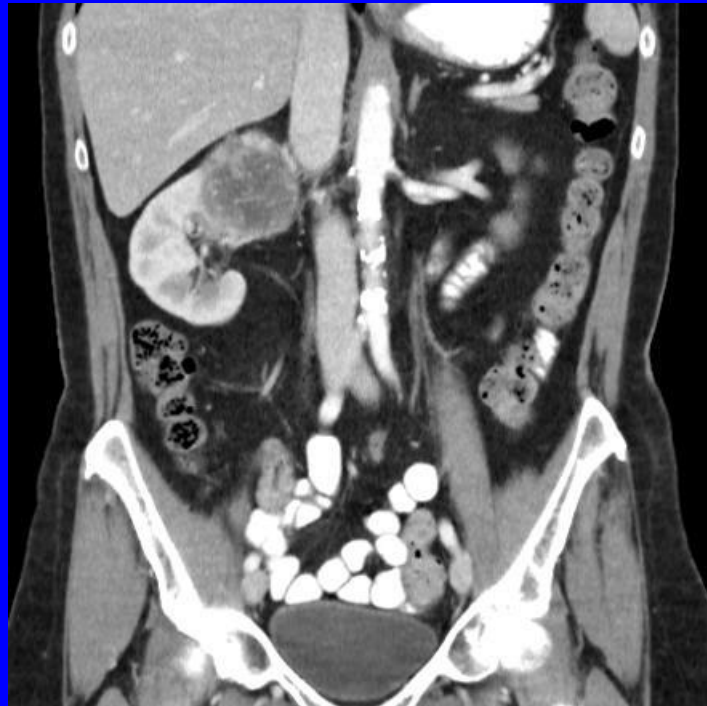

Renal cell carcinoma

Thank you