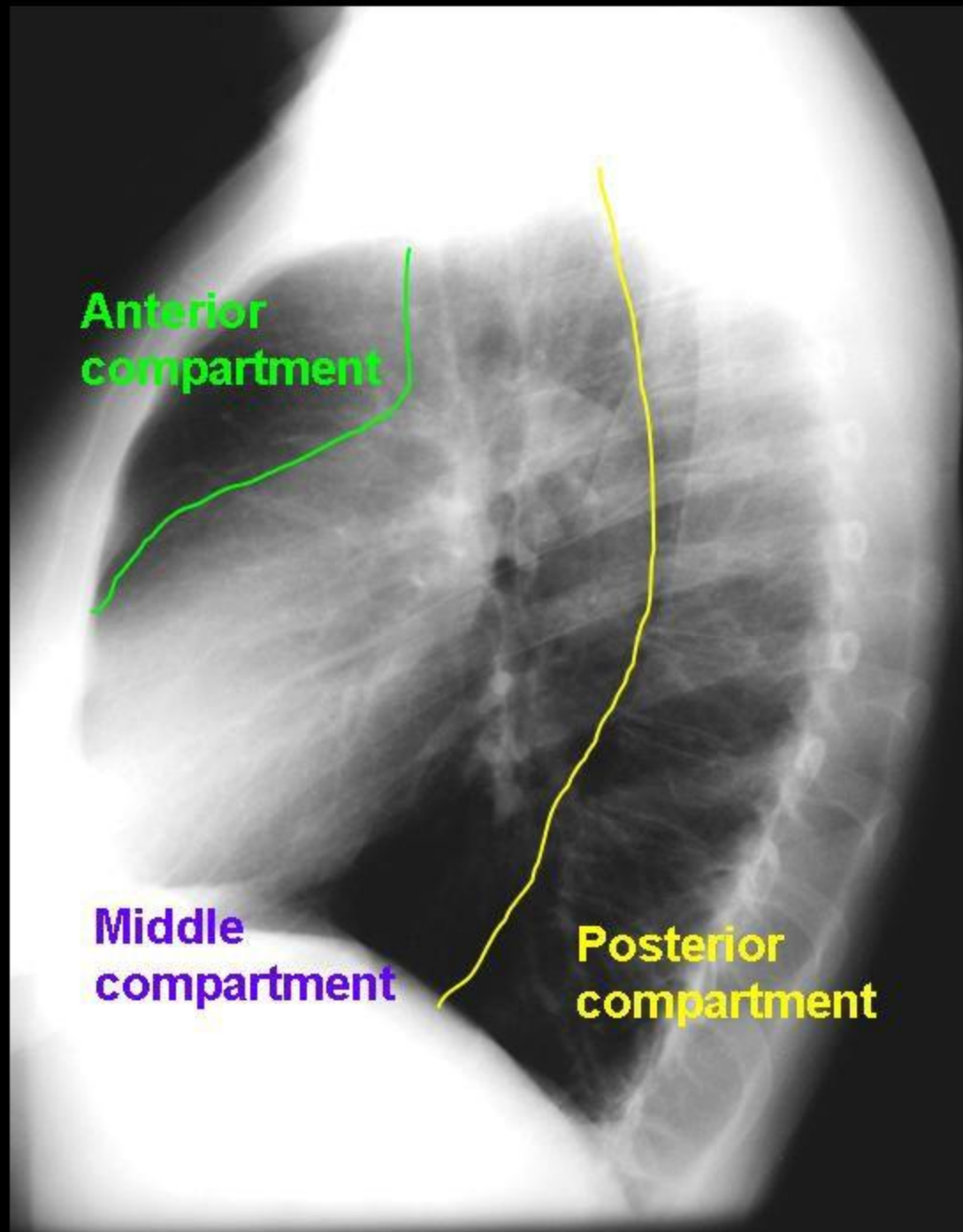










Abdomen AP



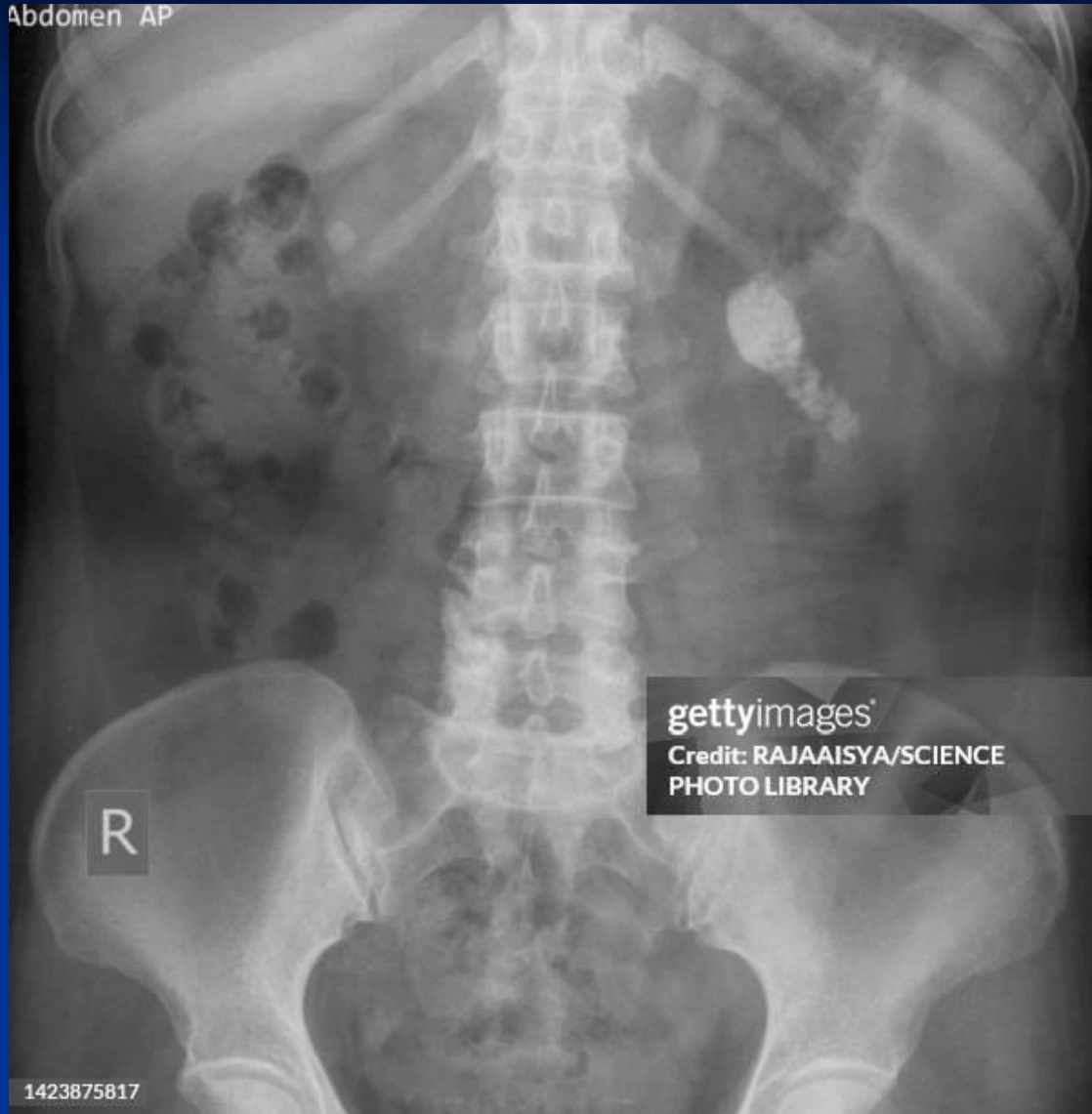

1423875817



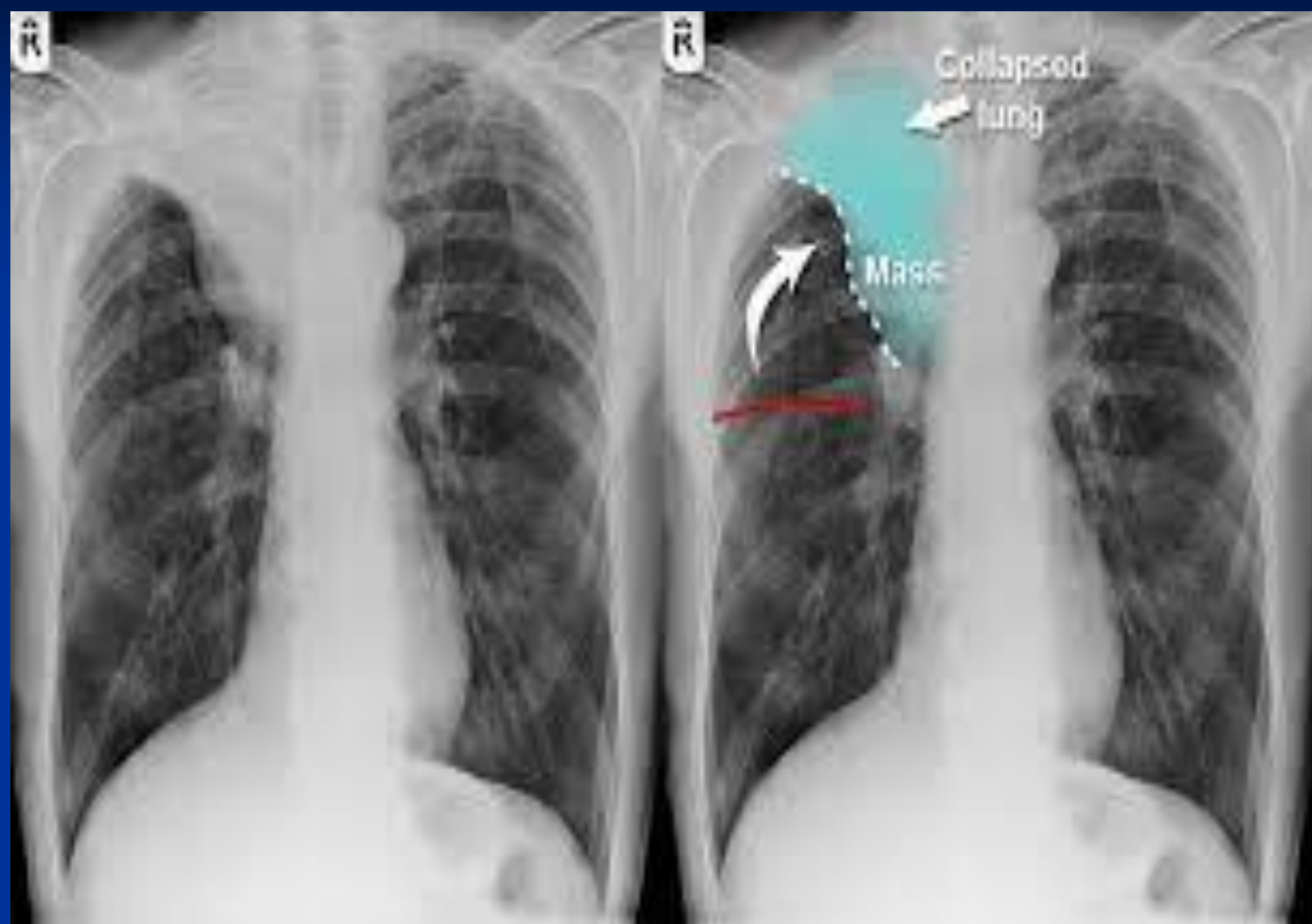

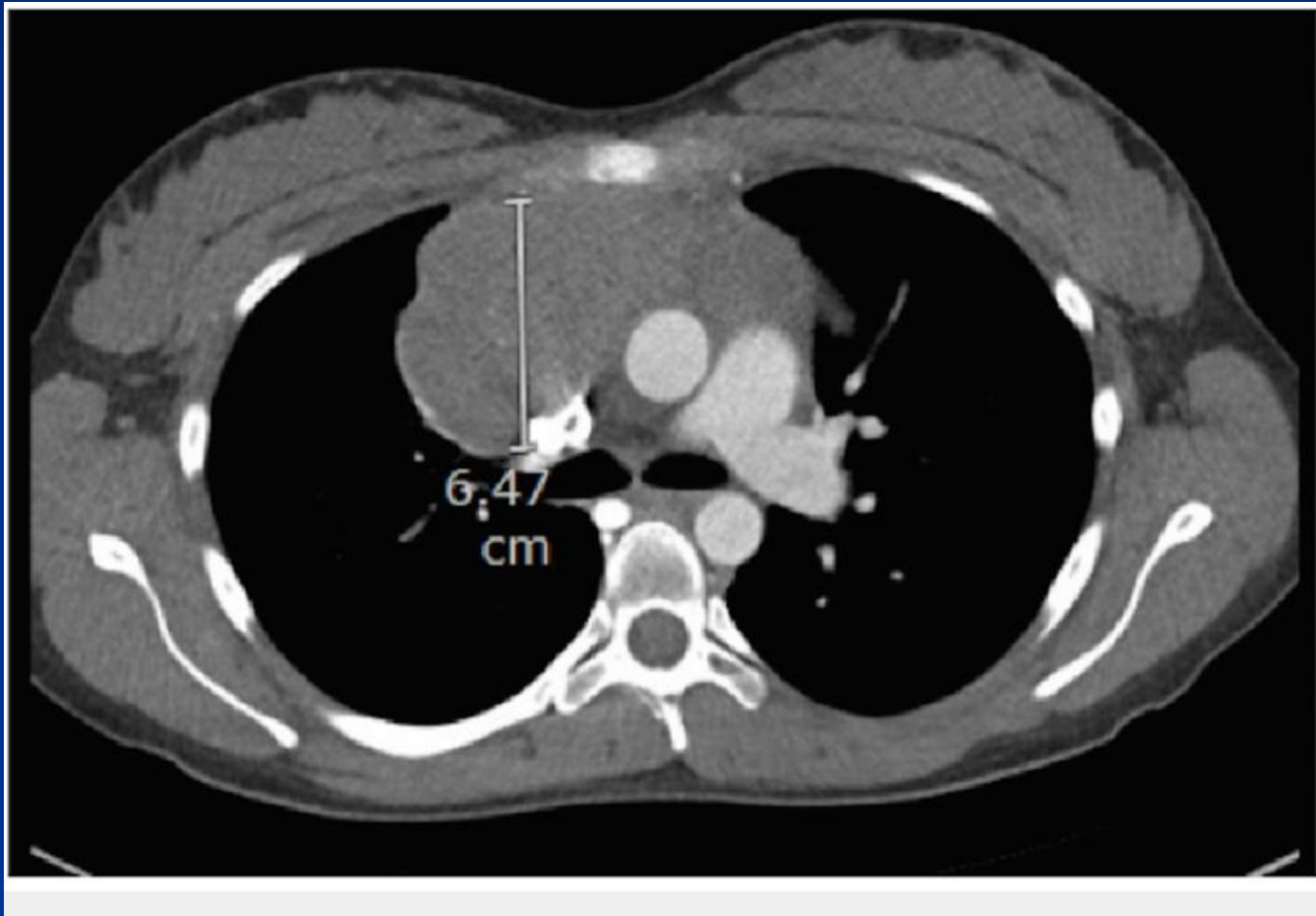

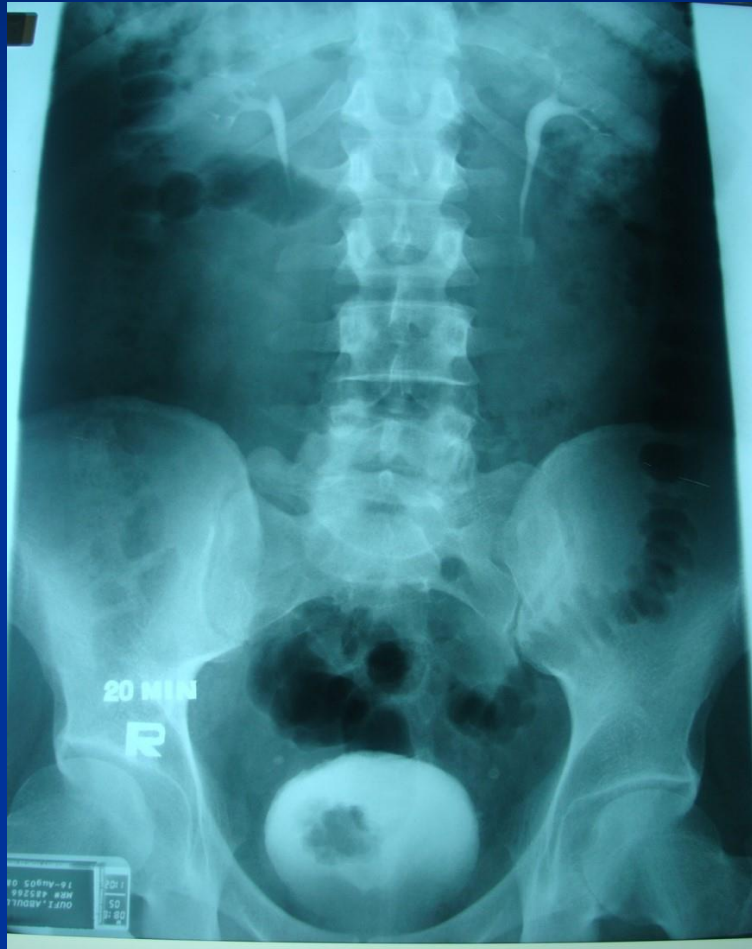

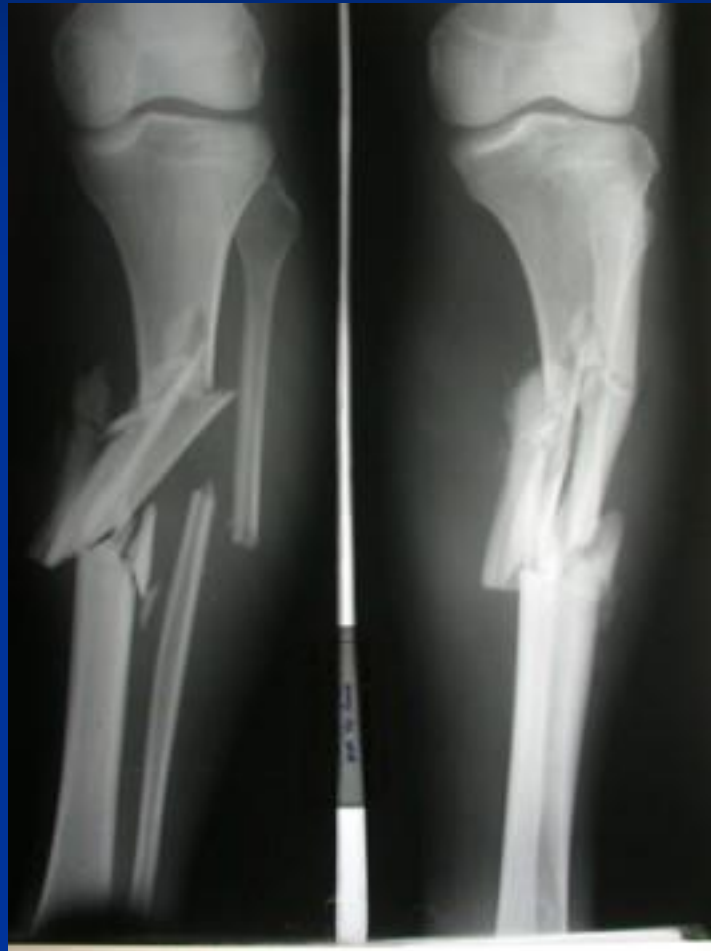

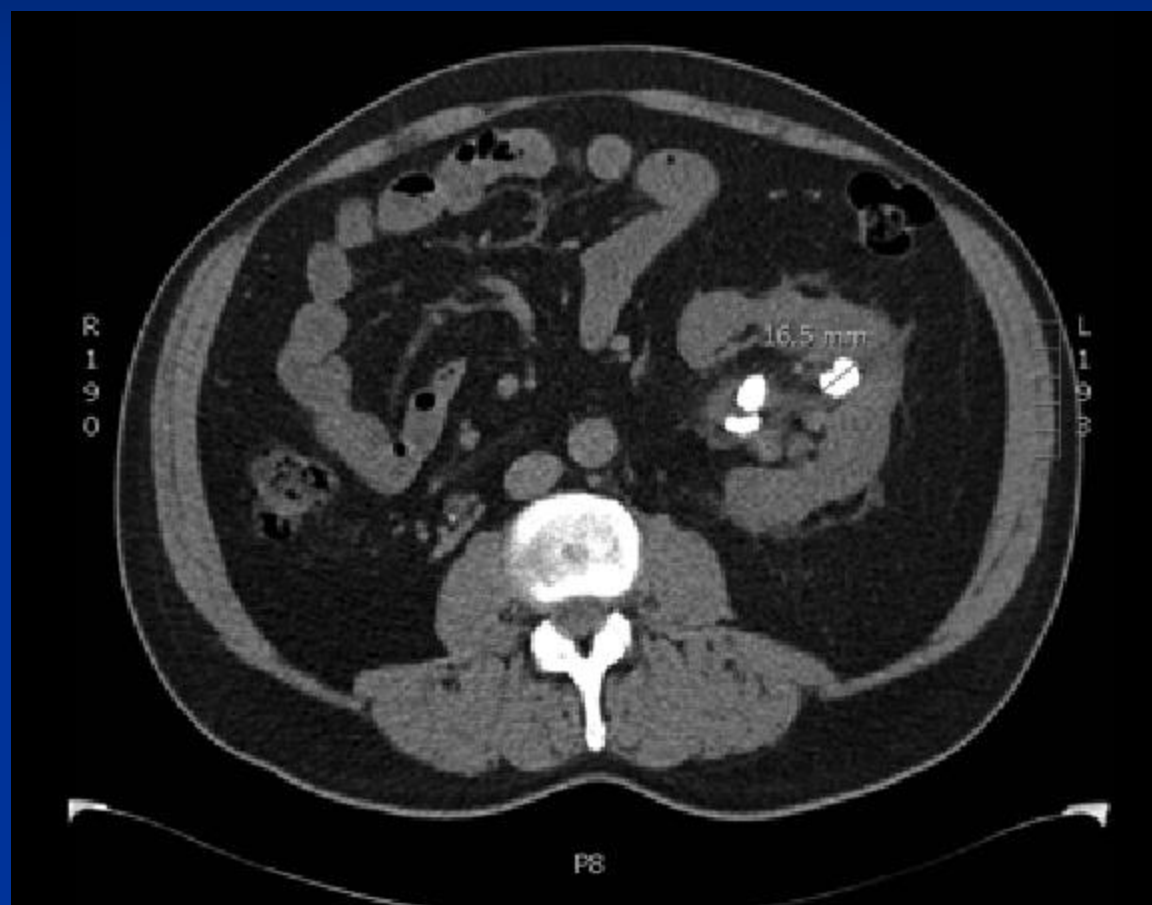

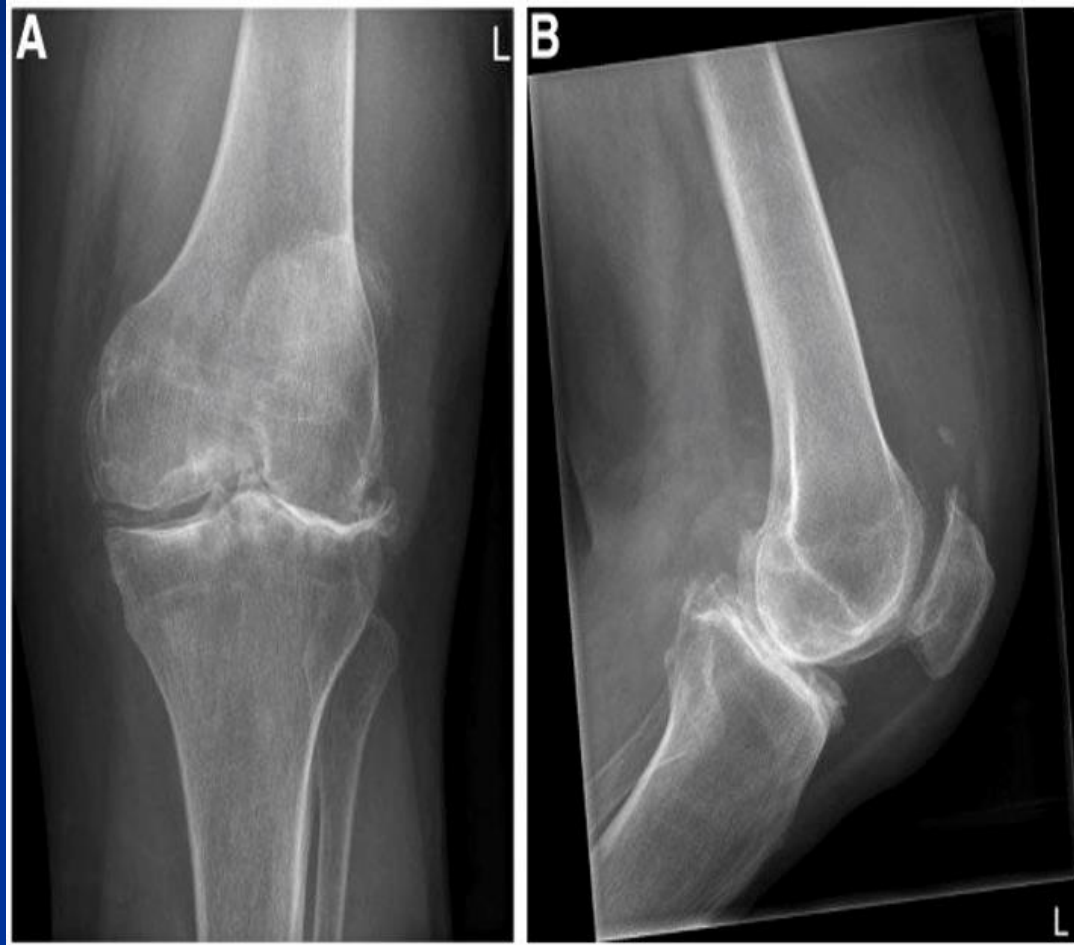

Figure 3: Adenomyosis

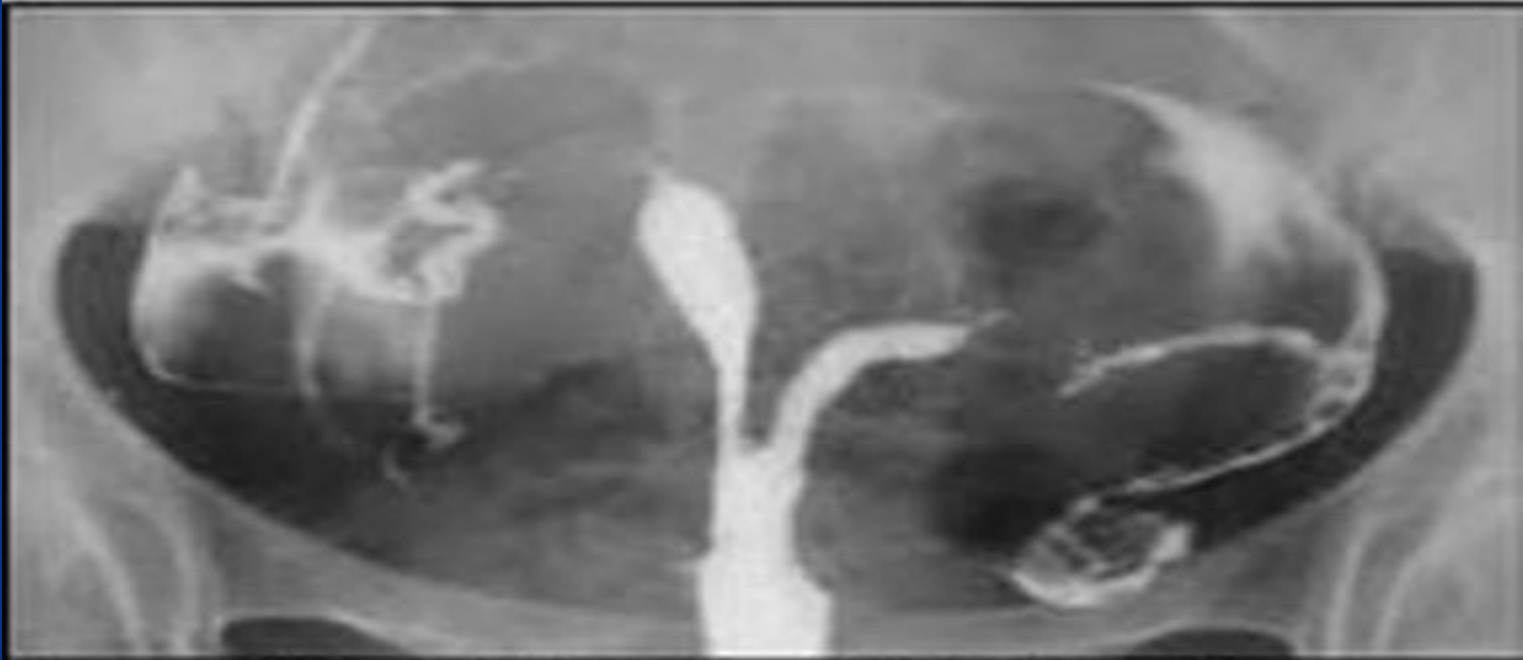

Figure 4: Bicornuate unicornis uterine cavity

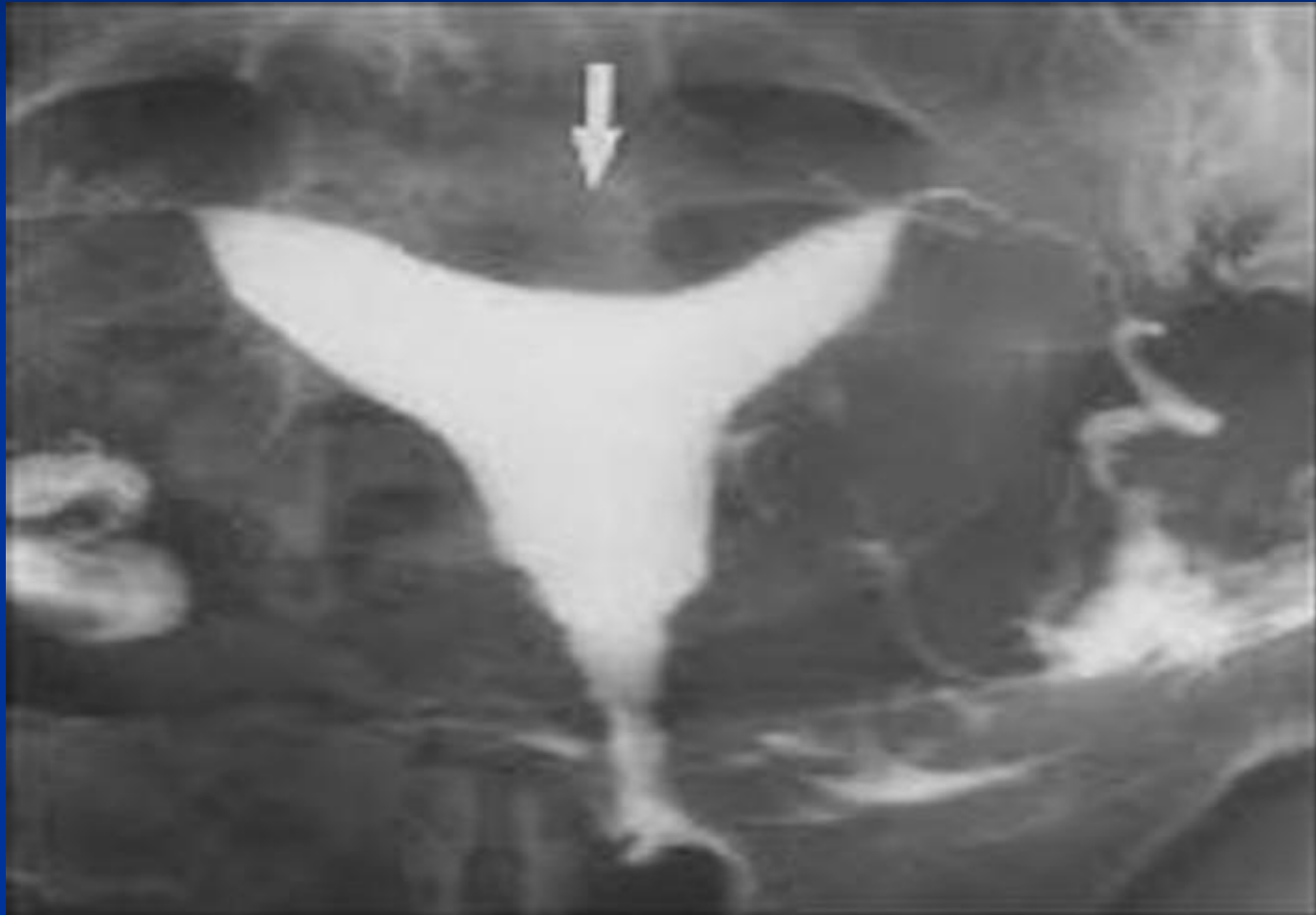

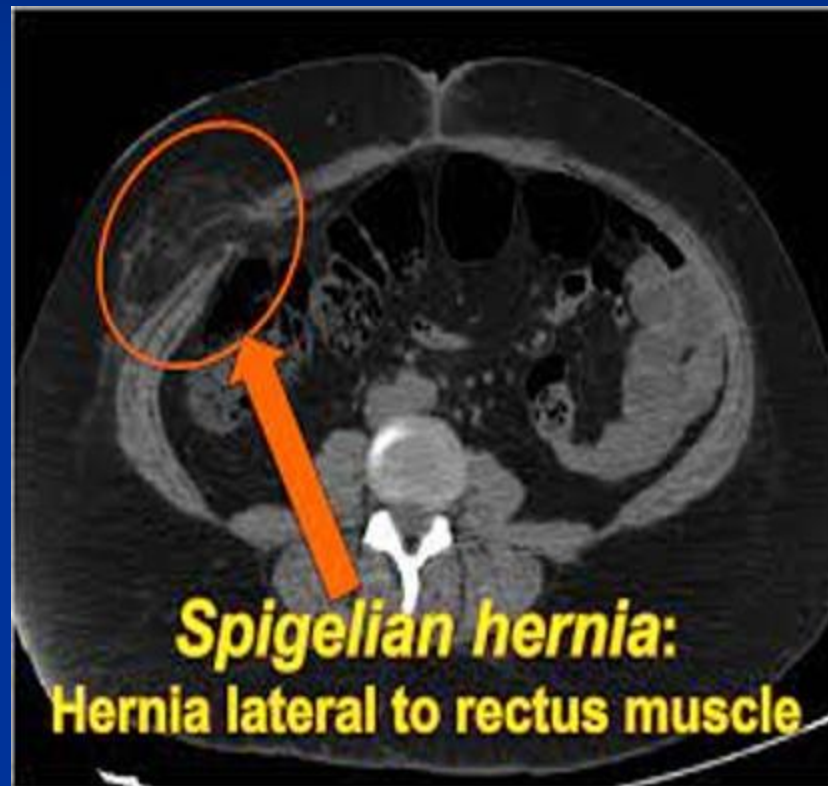

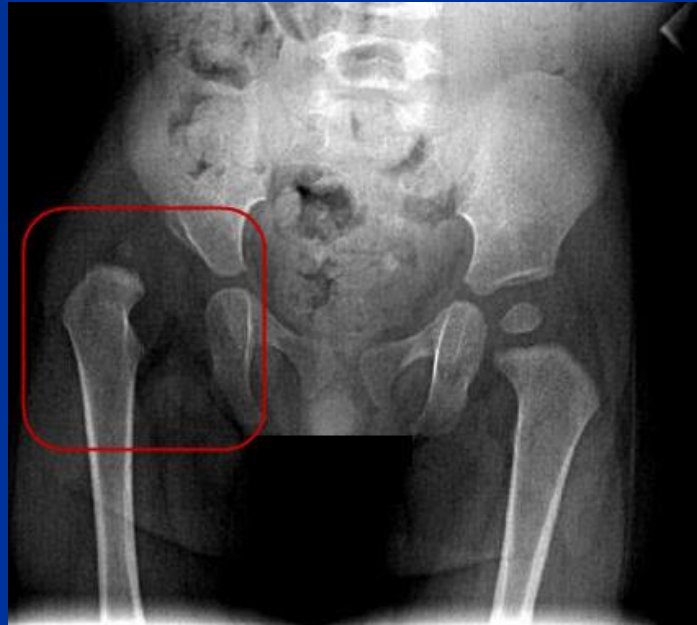

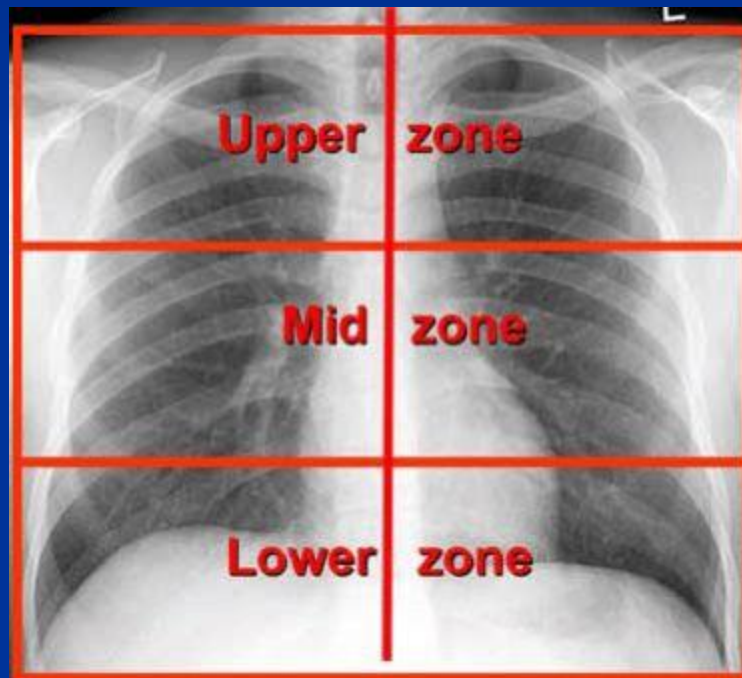

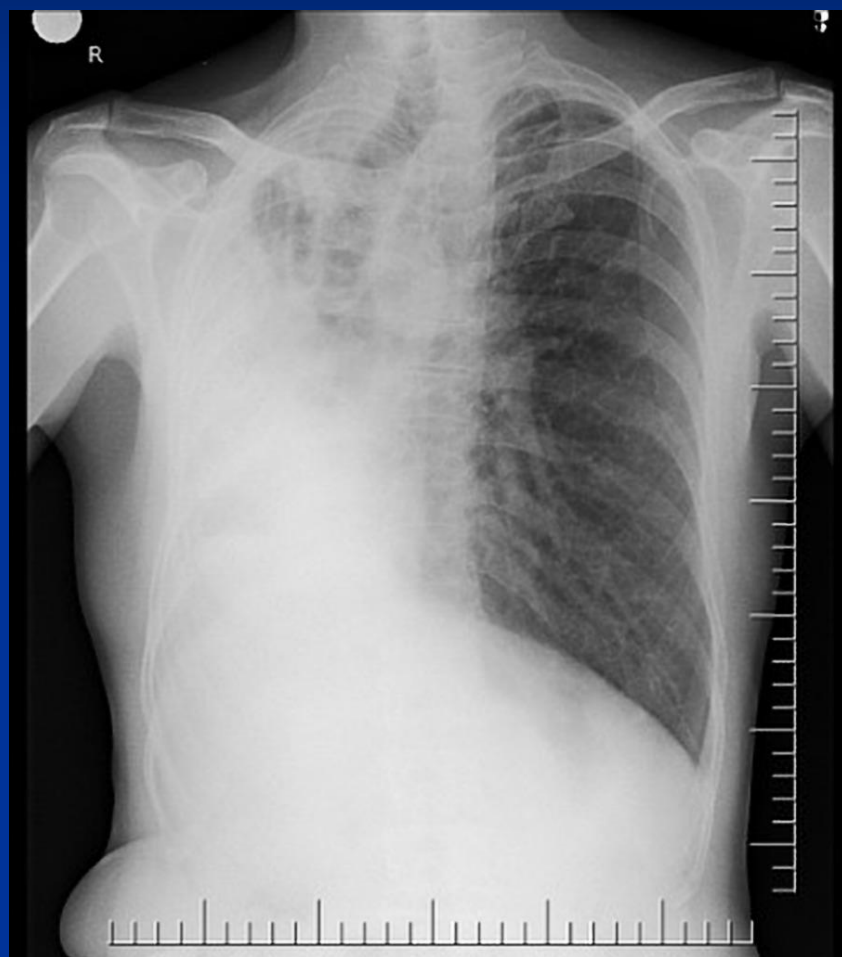

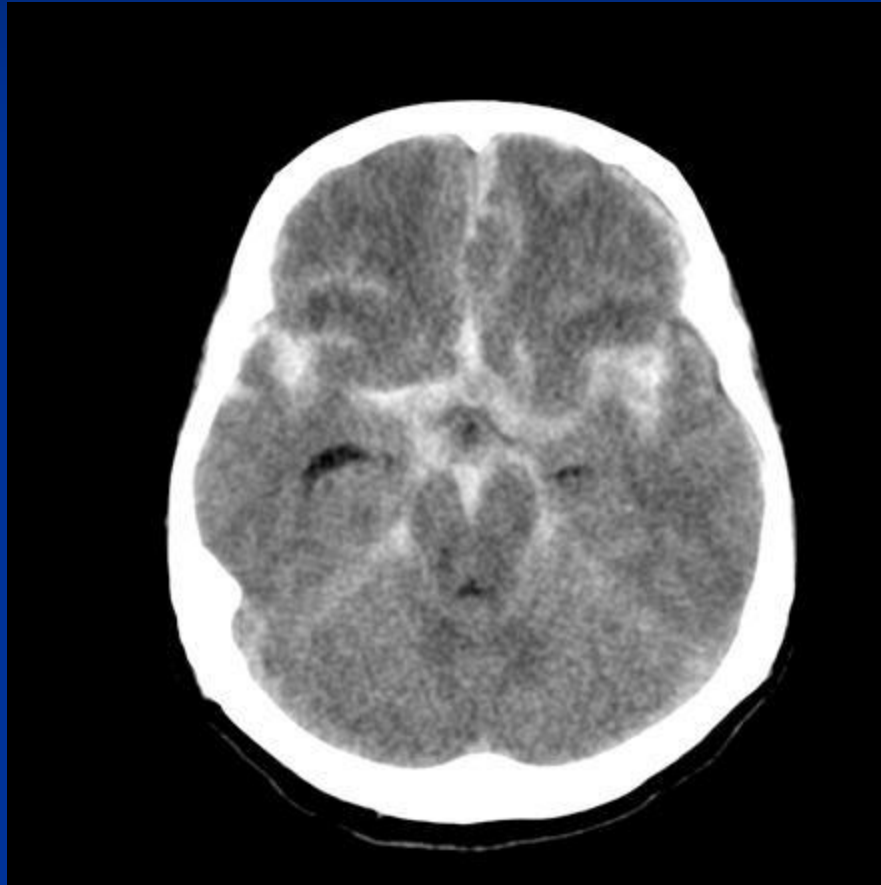

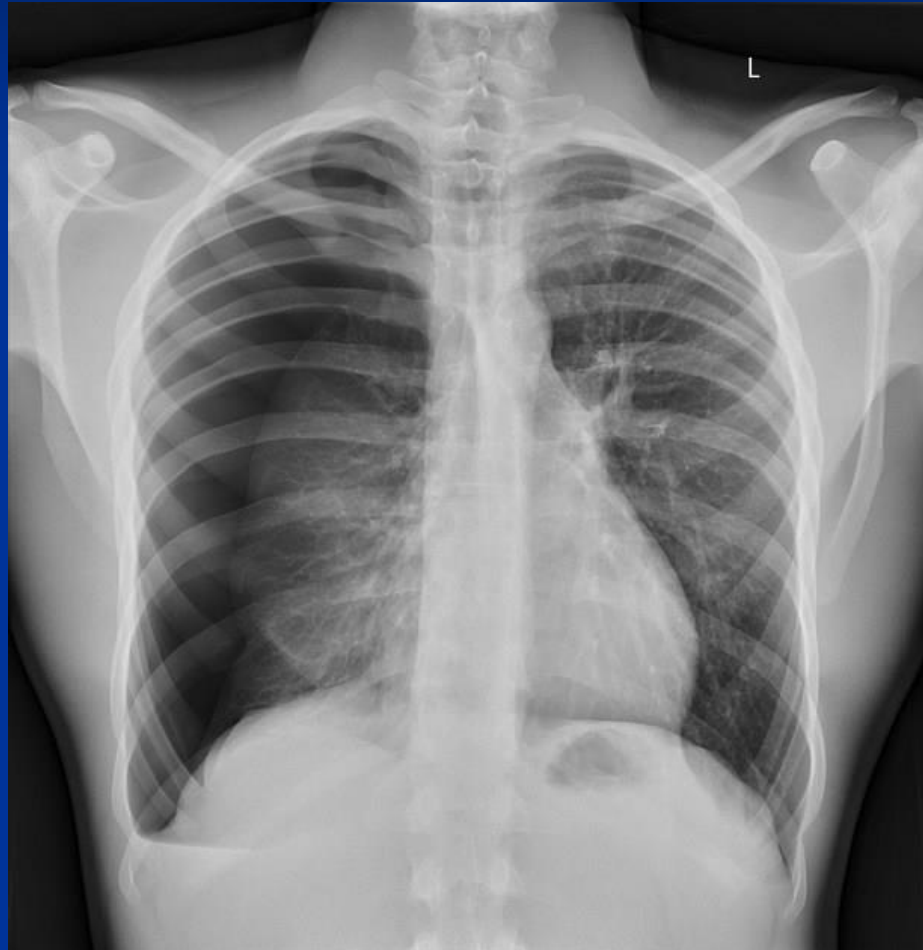

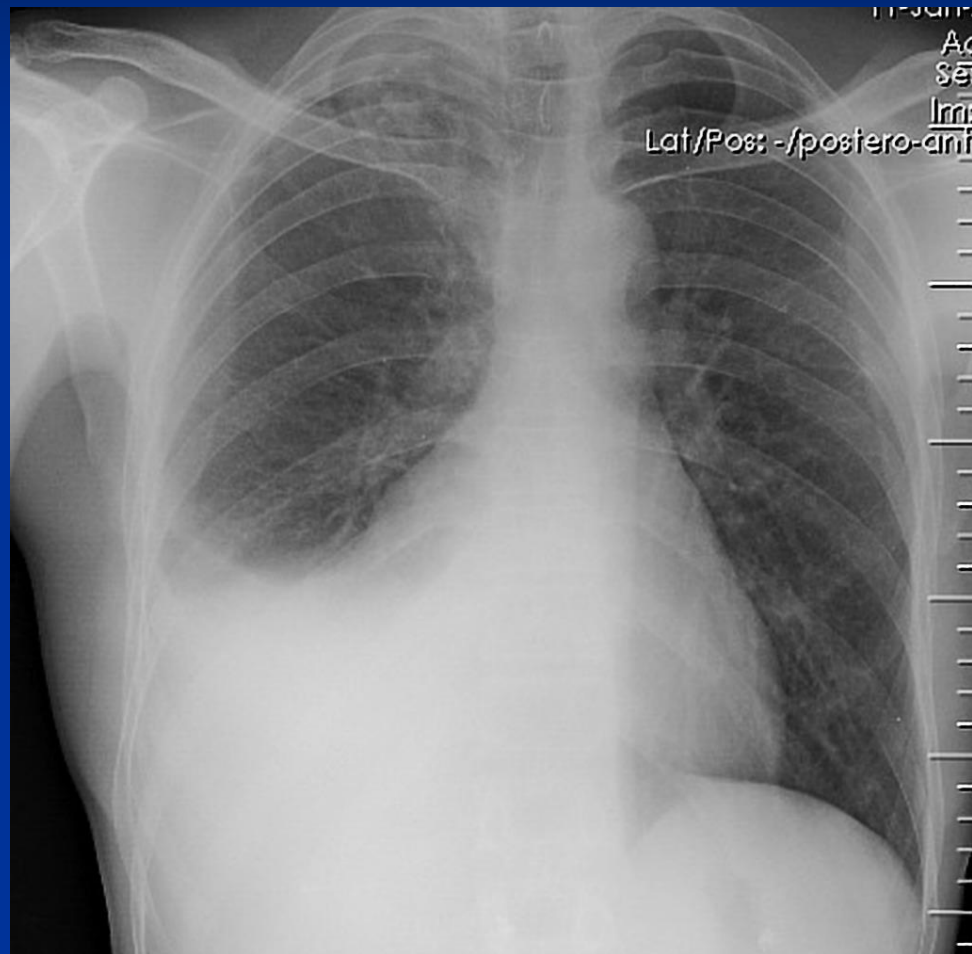

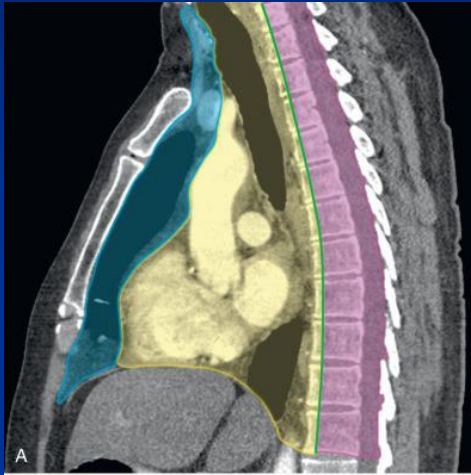

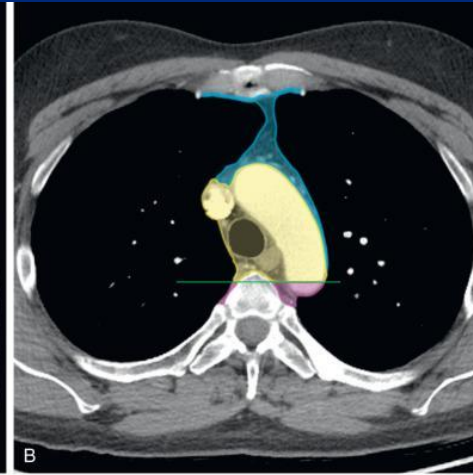

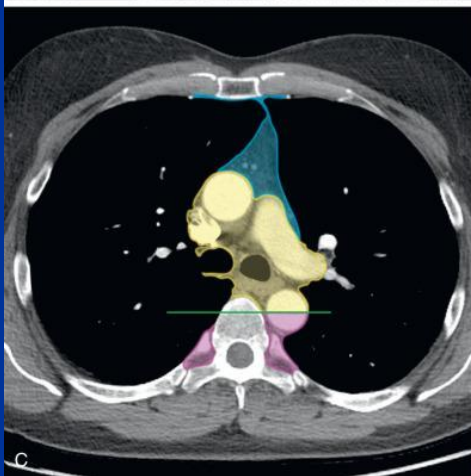

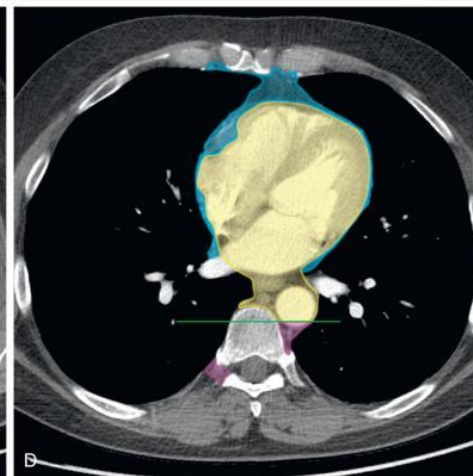

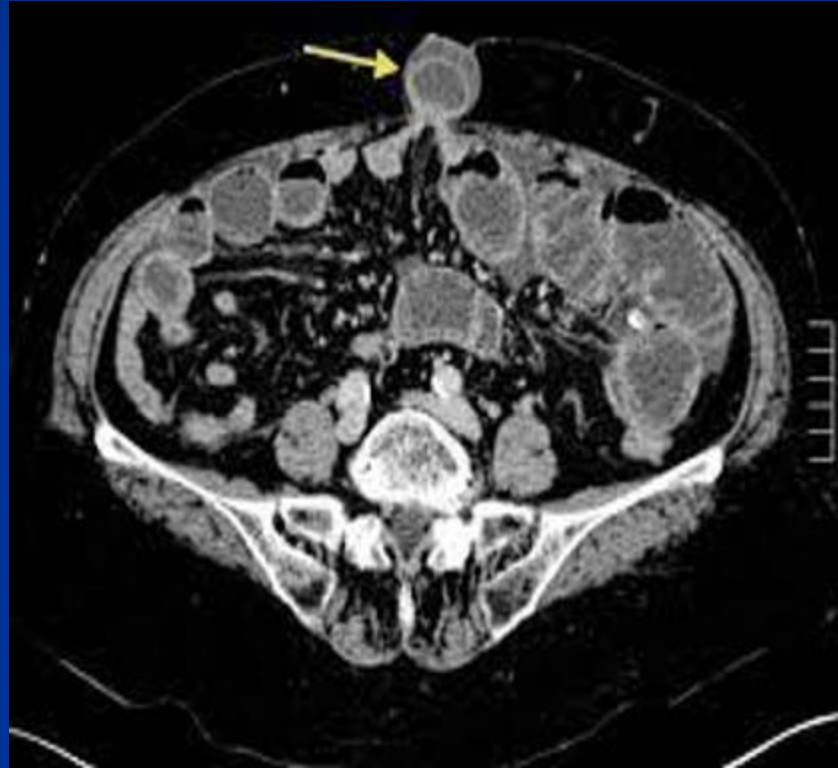

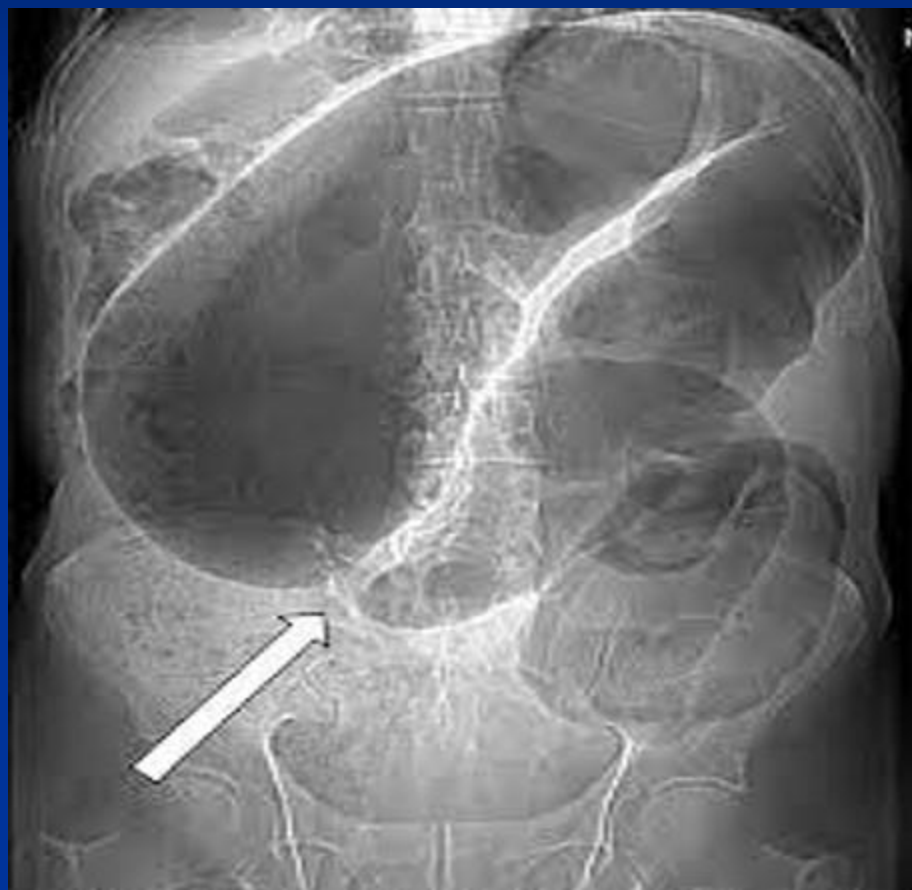

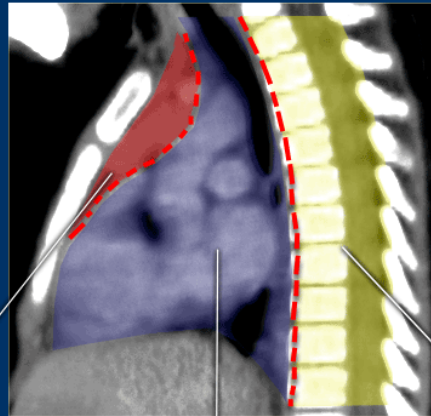

Anterior

Soft tissue
Lymphoma
Hyperplasia

Fat
Germ Cell Tumor
Thymolipoma

Water
Lymphangioma

Middle

Foregut
duplication cysts

Lymph nodes
Granulomatous
Metastatic
Lymphoma/Leukemia

Low Attenuation
TB
Fungal

Calcified
TB
Fungal
Osteosarcoma

Posterior

Virtually always
neurogenic origin

1st decade
usually malignant
Most commonly
neuroblastoma

2nd decade
usually benign
Ganglioneuroma
Neurofibroma
Rarely schwannoma
Extramedullary
hematopoiesis

